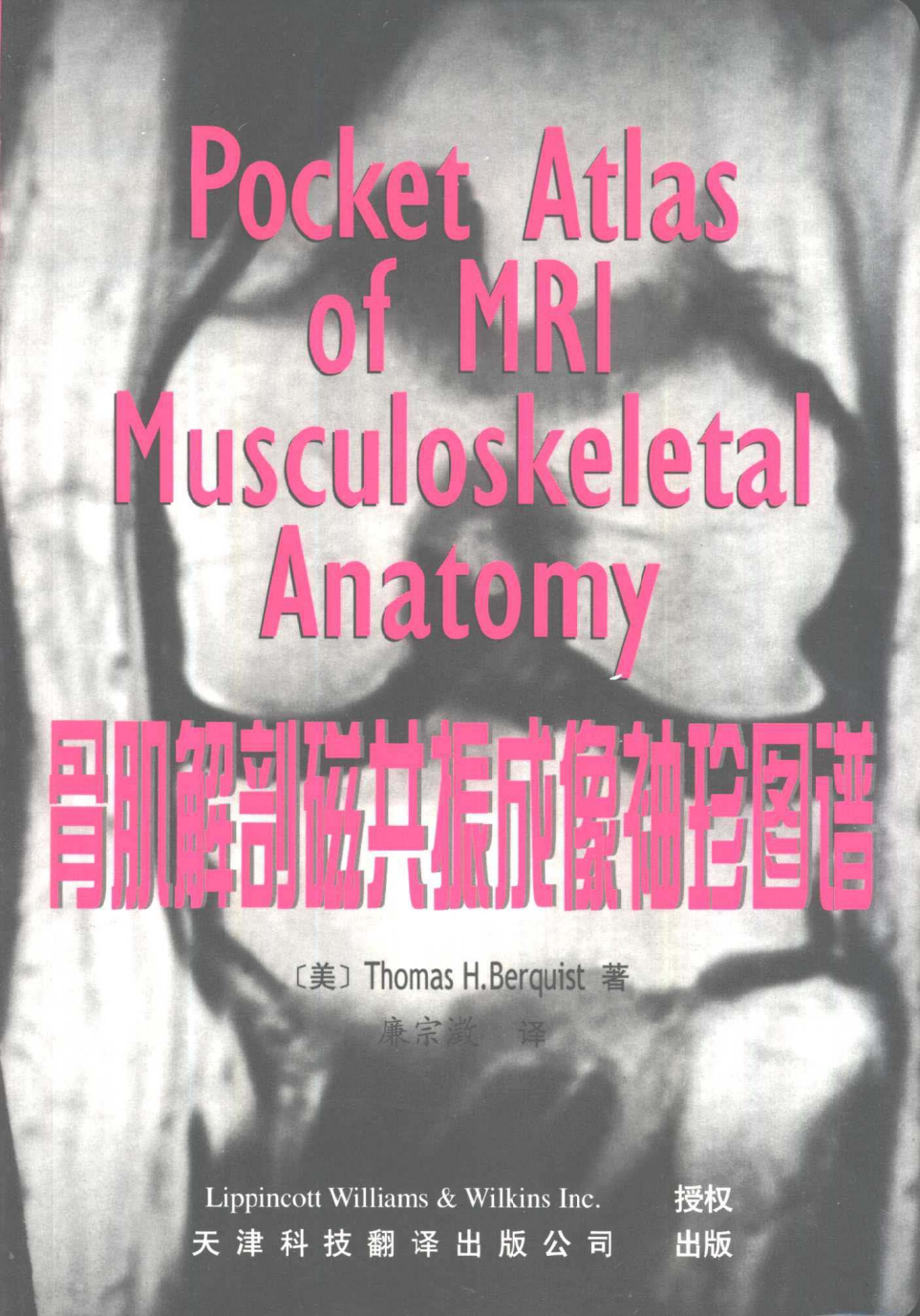




# Pocket Atlas of MRI Musculoskeletal Anatomy

## 骨肌解剖磁共振成像袖珍图谱

〔美〕 Thomas H. Berquist 著

廉宗澍 译

Lippincott Williams & Wilkins Inc.  
天津科技翻译出版公司

授权  
出版

Pocket Atlas of MRI  
Musculoskeletal Anatomy

# 骨肌解剖磁共振成像袖珍图谱

---

〔美〕 Thomas H. Berquist 著  
廉宗澂 译

Lippincott Williams & Wilkins Inc. 授权  
天津科技翻译出版公司 出版

---

著作权合同登记号：图字：02-2001-35

---

## 图书在版编目 (CIP) 数据

骨肌解剖磁共振成像袖珍图谱 / (美) 比奎斯特 (Berquist, T. H.) 著; 廉宗澍译. —天津: 天津科技翻译出版公司, 2001.5

书名原文: Pocket Atlas of MRI Musculoskeletal Anatomy

ISBN 7-5433-1305-7

I. 骨… II. ①比… ②廉… III. 肌肉骨骼系统—人体解剖—核磁共振—成像—图谱—英、汉 IV. R322.7-64

中国版本图书馆 CIP 数据核字 (2001) 第 19647 号

---

Copyright © 1995 by The Mayo Clinic Foundation.

All rights reserved. This book is protected by copyright. No part of this book may be reproduced in any form or by any means, including photocopying, or utilized by any information storage and retrieval system without written permission from the copyright owner.

授权单位: Lippincott Williams & Wilkins Inc.

出版: 天津科技翻译出版公司

出版人: 邢淑琴

地址: 天津市南开区白堤路 244 号

邮政编码: 300192

电话: 022-87893561

传真: 022-87892476

E-mail: tsttbc@public.tpt.tj.cn

印刷: 深圳美光彩色印刷股份有限公司

发行: 全国新华书店

版本记录: 787 × 1092 32 开本 3.25 印张 71 千字

2001 年 5 月第 1 版 2001 年 5 月第 1 次印刷

印数: 1—3000 册 定价: 13.00 元

(如发现印装问题, 可与出版社调换)

## Preface 序

---

本图谱是作为一本便携式骨肌系统解剖参考书设计而成的。书中未包括头和脊柱这两部分。图像以磁共振成像常用的轴面、冠状面和矢状面显示。熟悉矢状面和冠状面解剖特别重要，因为这些平面用于常规磁共振成像检查。大多数图像用自旋回波序列完成，为典型的T1加权或质子密度序列。扫描层面厚度因扫描部位而异。薄层(3~5mm)用于关节，厚层(0.5~1cm)用于非关节部位。解剖结构用数字标记，每页上端附有说明。每幅解剖层面用线条图说明扫描平面和水平。

本图谱适于从事诊断或需要进行磁共振成像检查的各级住院医师及学习骨肌解剖的医学生使用。

## Translator's Words 译者序

---

随着影像技术的迅速发展，影像诊断学在临床医学领域中的作用不断增大，在许多疾病的诊治中发挥了不可取代的作用。影像诊断学是以人体解剖学，特别是断面解剖为基础的专业，熟悉正常人体解剖断面、了解不同断面内的各种解剖结构在不同成像技术（如CT和MRI）上的形态是至关重要的。当前国内尚缺少比较系统详尽的影像学正常人体解剖图谱，特别是能够放在工作服衣袋内伸手可用的袖珍图谱尤为罕见。

天津科技翻译出版公司应广大专业工作者要求，自国际市场选择了八本最新版本的袖珍图谱，包括头颅、头颈、脊柱、男女骨盆、骨肌、人体（除头和脊柱之外）等，其中六册为MRI图谱，两册为CT图谱。图谱图像质量上乘，专业针对性强，除影像科医师和技师外，对于神经科、神经外科、骨科、眼科、耳鼻喉科、泌尿外科等各专科医师也是必要的参考书。为了使读者熟悉解剖专业英语词汇，便于查阅英文解剖参考书，本书并用中文和英文两种词汇。由于译者水平有限，译文中错误之处，尚祈读者斧正。

廉宗澍

## Contents 目录

---

|                            |    |
|----------------------------|----|
| Shoulder 肩 .....           | 1  |
| Arm 上臂 .....               | 14 |
| Elbow 肘 .....              | 21 |
| Forearm 前臂 .....           | 30 |
| Hand and Wrist 手和腕 .....   | 33 |
| Pelvis and Hips 骨盆和髋 ..... | 47 |
| Thigh 大腿 .....             | 58 |
| Knee 膝 .....               | 63 |
| Calf 小腿 .....              | 74 |
| Foot and Ankle 足和踝 .....   | 77 |
| Bibliography 参考文献 .....    | 97 |

**Shoulder Coil**

1. acromion
2. clavicle
3. acromioclavicular joint
4. trapezius muscle

**肩线圈**

1. 肩峰
2. 锁骨
3. 肩锁关节
4. 斜方肌



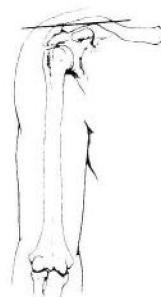

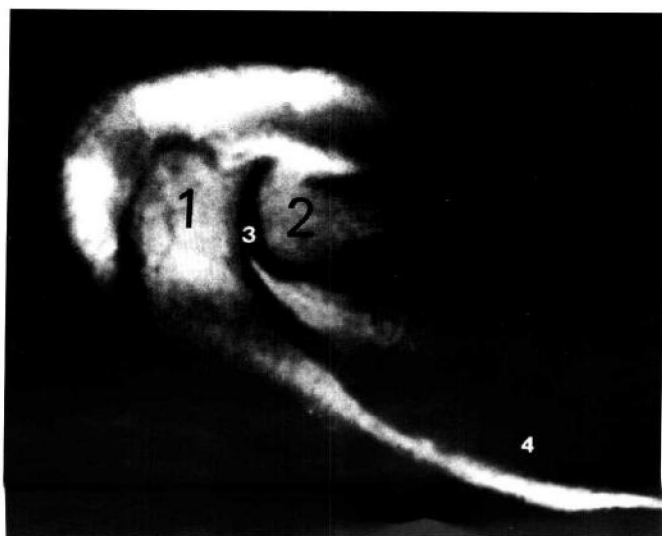

Lateral 外侧

SE 500/20

Medial 内侧

## Shoulder Coil

1. superior humeral head
2. clavicle
3. scapular spine
4. deltoid muscle
5. supraspinatus muscle
6. infraspinatus muscle
7. trapezius muscle

## 肩线圈

1. 上肱骨头
2. 锁骨
3. 肩胛冈
4. 三角肌
5. 冈上肌
6. 冈下肌
7. 斜方肌



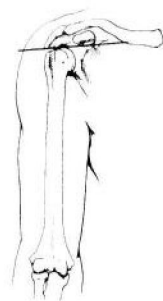

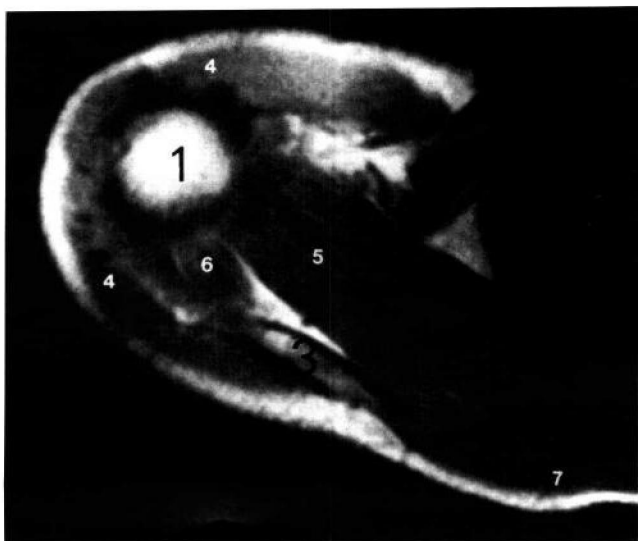

Lateral 外侧

SE 500/20

Medial 内侧

## Shoulder Coil

1. humeral head
2. coracoid
3. scapular spine
4. deltoid muscle
5. infraspinatus muscle
6. supraspinatus muscle
7. subclavius muscle

## 肩线圈

1. 肱骨头
2. 喙突
3. 肩胛区
4. 三角肌
5. 冈下肌
6. 冈上肌
7. 锁骨下肌



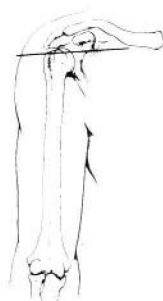

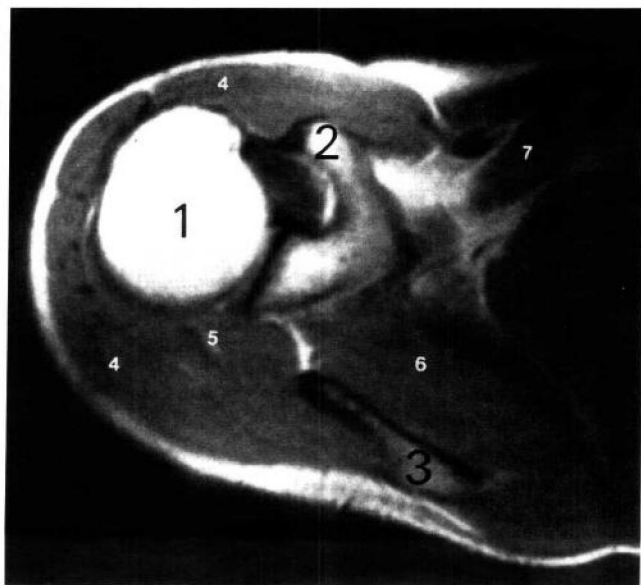

Lateral 外侧

SE: 500/20

Medial 内侧

## Shoulder Coil

1. humeral head
2. glenoid
3. biceps tendon
4. deltoid muscle
5. infraspinatus muscle
6. subscapularis muscle
7. coracobrachialis muscle

## 肩线圈

1. 肱骨头
2. 肩关节盂
3. 二头肌腱
4. 三角肌
5. 冈下肌
6. 肩胛下肌
7. 喙肱肌



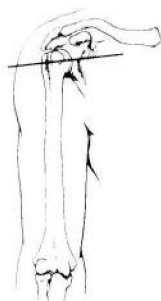

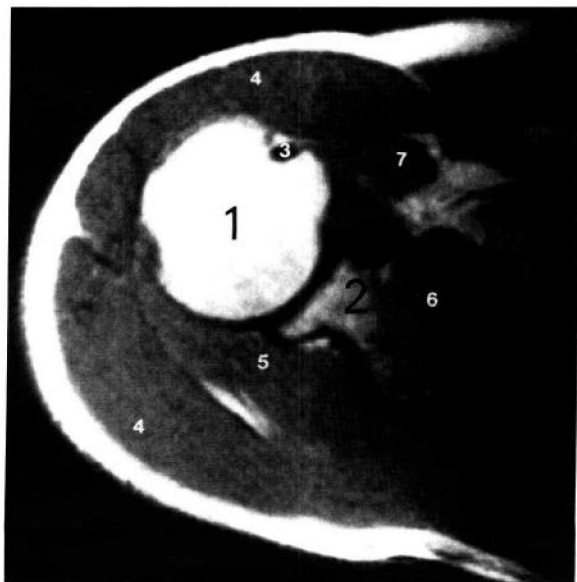

Lateral 外侧

SE 500/20

Medial 内侧

## Shoulder Coil

1. deltoid muscle
2. trapezius muscle
3. clavicle
4. coracoid
5. lesser tuberosity
6. greater tuberosity
7. subscapularis muscle
8. supraspinatus muscle
9. biceps tendon

## 肩线圈

1. 三角肌
2. 斜方肌
3. 锁骨
4. 喙突
5. 肱骨小结节
6. 肱骨大结节
7. 肩胛下肌
8. 冈上肌
9. 二头肌腱



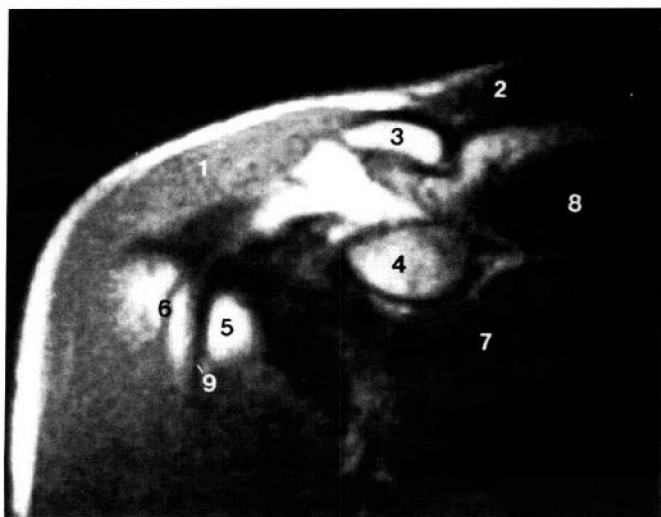

SE 500/20

## Shoulder Coil

1. acromion
2. clavicle
3. glenoid
4. deltoid muscle
5. supraspinatus muscle
6. supraspinatus tendon
7. subscapularis muscle
8. coracobrachialis muscle

## 肩线圈

1. 喙突
2. 锁骨
3. 肩关节盂
4. 三角肌
5. 冈上肌
6. 冈上肌腱
7. 冈下肌
8. 喙肱肌

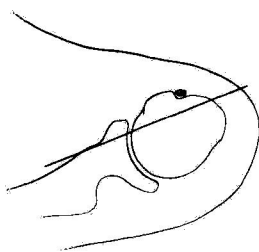

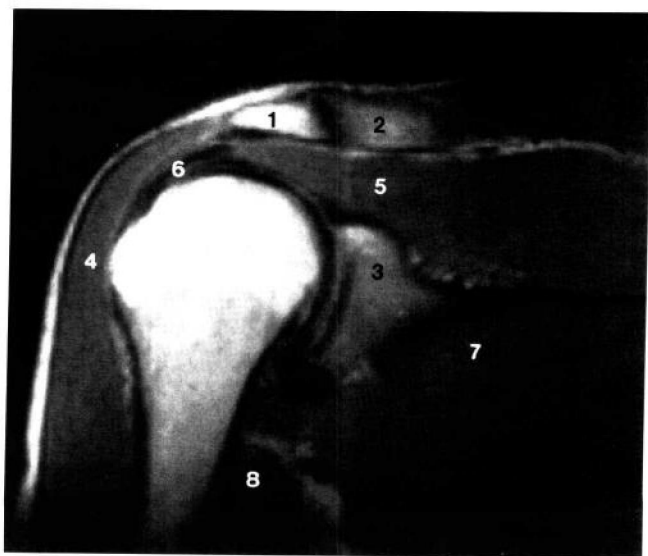

## Shoulder Coil

1. acromion
2. glenoid
3. trapezius muscle
4. supraspinatus muscle
5. supraspinatus tendon
6. deltoid muscle
7. humeral head
8. teres major muscle
9. suprascapular artery and nerve

## 肩线圈

1. 肩峰
2. 肩关节盂
3. 斜方肌
4. 冈上肌
5. 冈上肌腱
6. 三角肌
7. 肱骨头
8. 大圆肌
9. 肩胛上动脉和神经



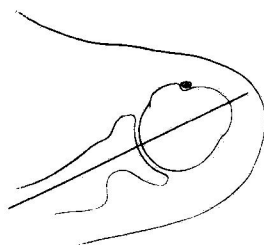

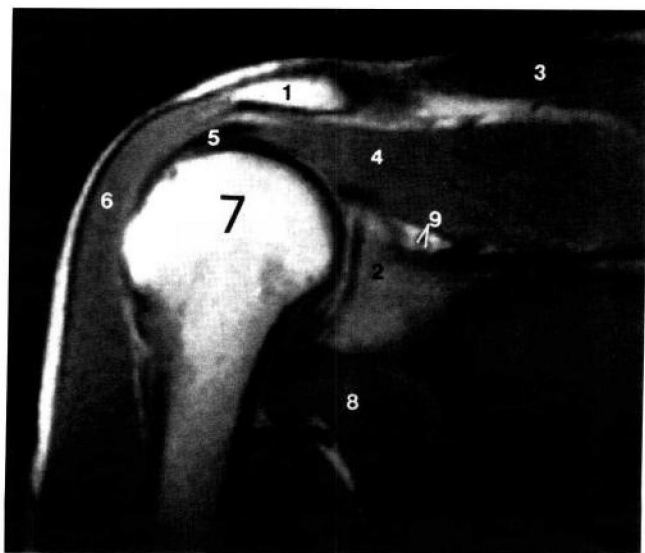

SC 500 '20

## Shoulder Coil

1. acromion
2. humeral head
3. glenoid
4. trapezius muscle
5. supraspinatus muscle
6. deltoid muscle
7. inferior glenoid labrum

## 肩线圈

1. 肩峰
2. 肱骨头
3. 肩关节盂
4. 斜方肌
5. 冈上肌
6. 三角肌
7. 肩关节盂下唇



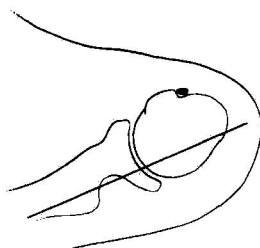

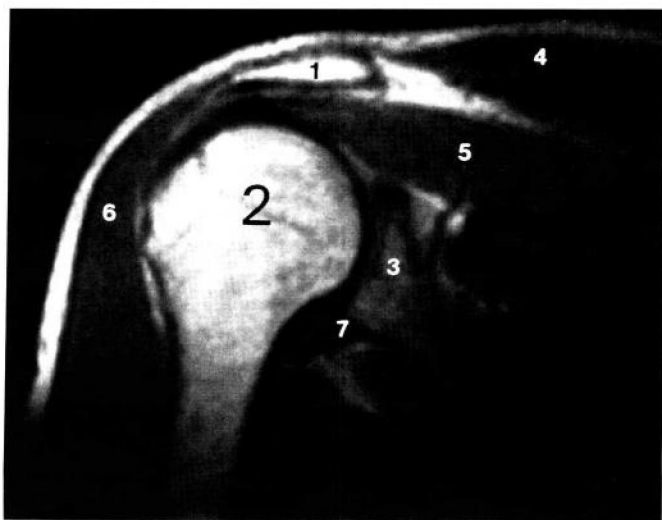

SE 500/20

## Shoulder Coil

1. humeral head
2. supraspinatus tendon
3. infraspinatus tendon
4. deltoid muscle
5. teres minor muscle
6. teres major muscle
7. infraspinatus muscle

## 肩线圈

1. 肱骨头
2. 冈上肌腱
3. 冈下肌腱
4. 三角肌
5. 小圆肌
6. 大圆肌
7. 冈下肌



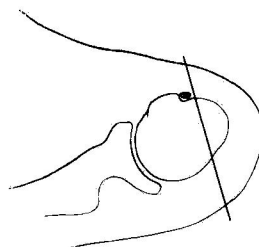

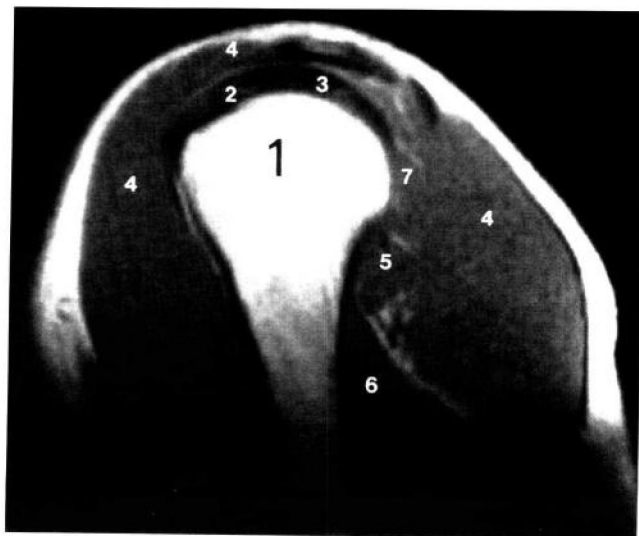

SE 500/20

## Shoulder Coil

1. humeral head
2. acromion
3. deltoid muscle
4. supraspinatus muscle and tendon
5. infraspinatus muscle and tendon
6. biceps tendon
7. teres minor muscle
8. pectoralis major muscle

## 肩线圈

1. 肱骨头
2. 肩峰
3. 三角肌
4. 冈上肌和肌腱
5. 冈下肌和肌腱
6. 二头肌腱
7. 小圆肌
8. 胸大肌



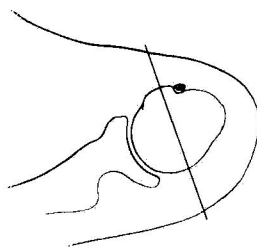

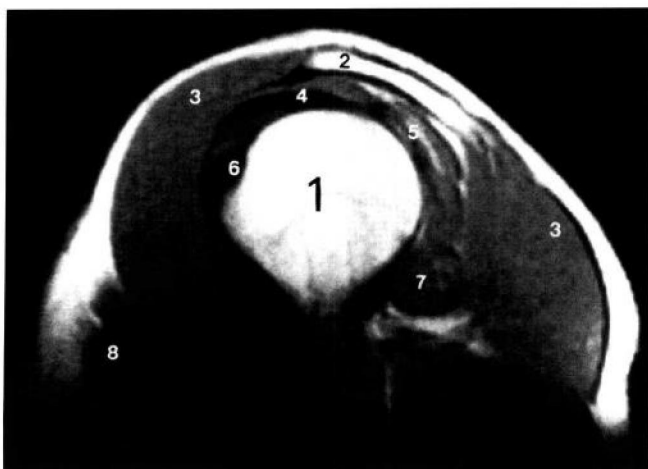

SE 500/20

## Shoulder Coil

1. humeral head
2. acromion
3. acromion clavicular joint
4. deltoid muscle
5. supraspinatus muscle and tendon
6. infraspinatus muscle
7. teres minor muscle
8. coracobrachialis muscle

## 肩线圈

1. 肱骨头
2. 肩峰
3. 肩峰锁骨关节
4. 三角肌
5. 冈上肌和肌腱
6. 冈下肌
7. 小圆肌
8. 喙肱肌



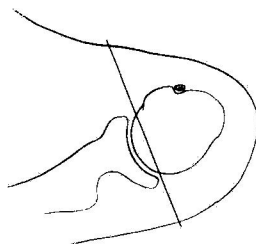

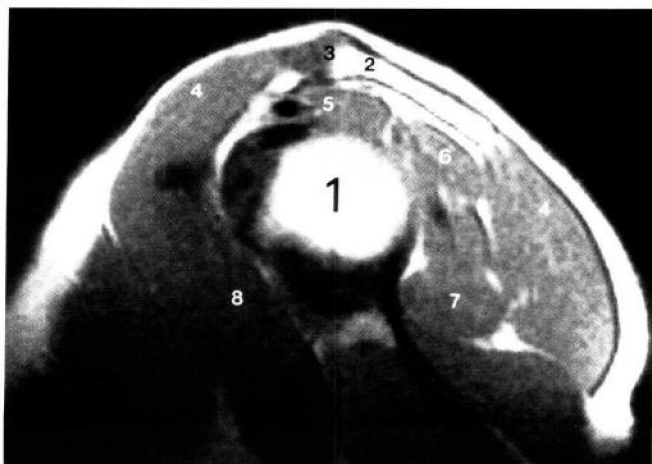

SE 500/20

## Shoulder Coil

1. glenoid
2. acromion
3. clavicle
4. coracoid
5. subscapularis muscle
6. coracobrachialis muscle
7. deltoid muscle
8. supraspinatus muscle and tendon
9. infraspinatus muscle
10. teres minor muscle
11. pectoralis major muscle

## 肩线圈

1. 肩关节盂
2. 肩峰
3. 锁骨
4. 喙突
5. 肩胛下肌
6. 喙肱肌
7. 三角肌
8. 冈上肌和肌腱
9. 冈下肌
10. 小圆肌
11. 胸大肌



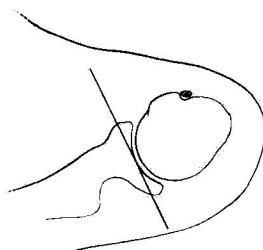

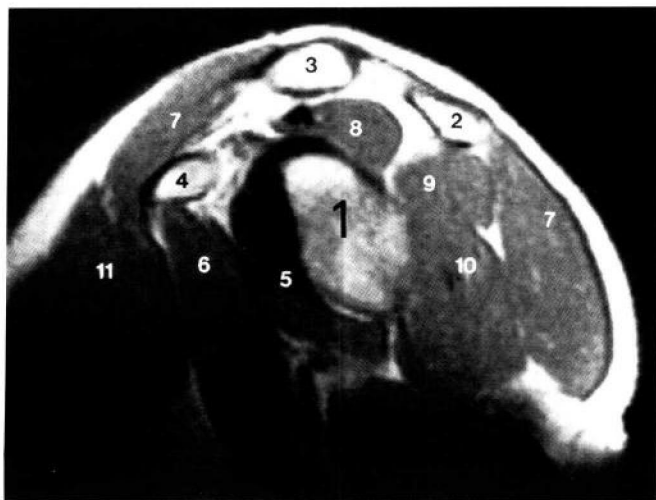

SE 500 /20

## Shoulder Coil

1. clavicle
2. coracoid
3. scapular spine
4. supraspinatus muscle
5. subscapularis muscle
6. deltoid muscle
7. infraspinatus muscle
8. pectoralis major muscle
9. pectoralis minor muscle

## 肩线圈

1. 锁骨
2. 喙突
3. 肩胛冈
4. 冈上肌
5. 肩胛下肌
6. 三角肌
7. 冈下肌
8. 胸大肌
9. 胸小肌



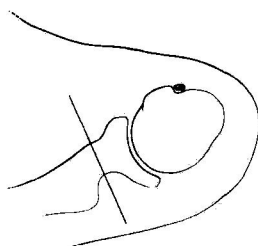

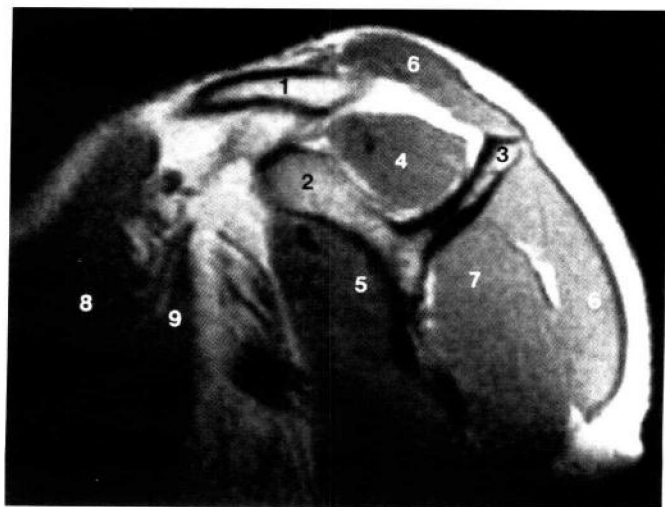

SE 500/20

## License Plate Coil

1. humerus
2. deltoid muscle
3. long head of triceps muscle
4. latissimus dorsi and teres major muscles
5. short head of biceps muscle
6. biceps tendon, long head
7. pectoralis major muscle
8. axillary artery and vein, and brachial plexus

## 执照牌线圈

1. 肱骨
2. 三角肌
3. 三头肌长头
4. 背阔肌和大圆肌
5. 二头肌短头
6. 二头肌腱, 长头
7. 胸大肌
8. 腋动脉和静脉, 臂丛

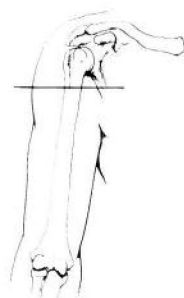

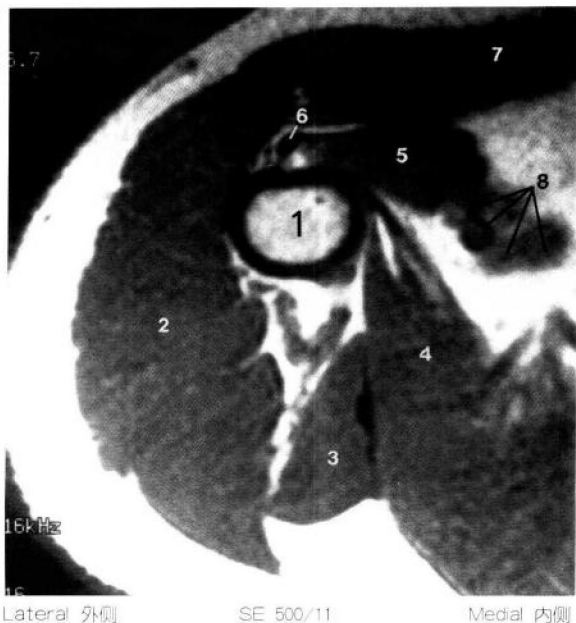

## License Plate Coil

1. humerus
2. deltoid muscle
3. triceps muscle, lateral head
4. triceps muscle, long head
5. triceps muscle, medial head
6. coracobrachialis muscle
7. biceps muscle, long head
8. brachial artery and vein, and median and ulnar nerves
9. radial nerve

## 执照牌线圈

1. 肱骨
2. 三角肌
3. 三头肌, 外侧头
4. 三头肌, 长头
5. 三头肌, 内侧头
6. 喙肱肌
7. 二头肌, 长头
8. 肱动脉和静脉, 正中和尺神经
9. 桡神经



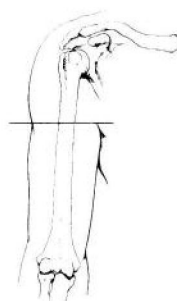

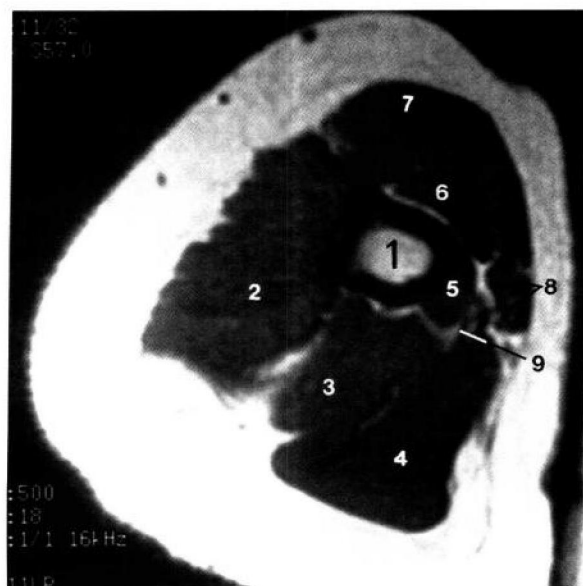

Lateral 外侧

SE 500/18

Medial 内侧

## License Plate Coil

1. humerus
2. long and short heads of biceps muscle
3. coracobrachialis muscle
4. brachial artery, vein, median and ulnar nerves
5. radial nerve
6. triceps muscle, medial head
7. triceps muscle, long head
8. triceps muscle, lateral head

## 执照牌线圈

1. 肱骨
2. 二头肌长头和短头
3. 喙肱肌
4. 肱动脉和静脉, 正中神经和尺神经
5. 桡神经
6. 三头肌, 内侧头
7. 三头肌, 长头
8. 三头肌, 外侧头



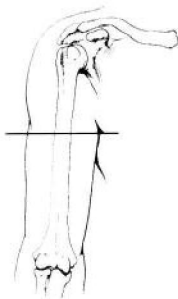

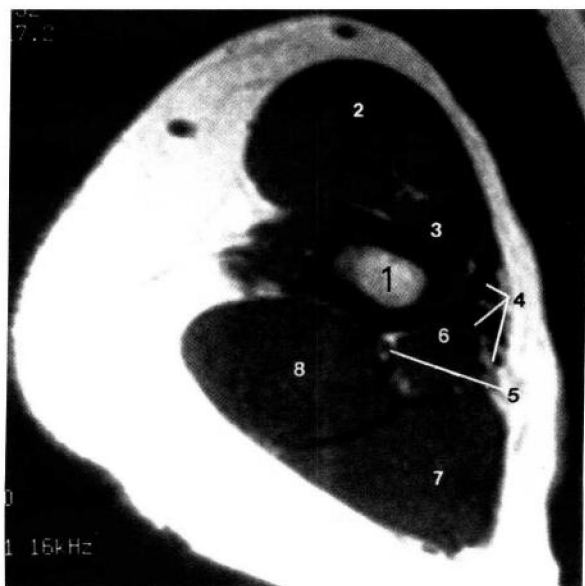

Lateral 外侧

SE 500/18

Medial 内侧

## License Plate Coil

1. humerus
2. biceps muscle, long and short heads
3. brachialis muscle
4. basilic vein
5. median nerve
6. ulnar nerve
7. brachial artery
8. triceps muscle, long head
9. triceps muscle, lateral head
10. radial nerve
11. cephalic vein

## 执照牌线圈

1. 肱骨
2. 二头肌, 长头和短头
3. 肱肌
4. 贵要正中静脉
5. 正中神经
6. 尺神经
7. 肱动脉
8. 三头肌, 长头
9. 三头肌, 外侧头
10. 桡神经
11. 头静脉



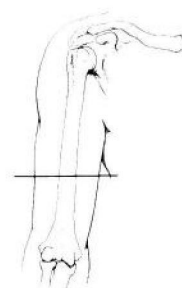

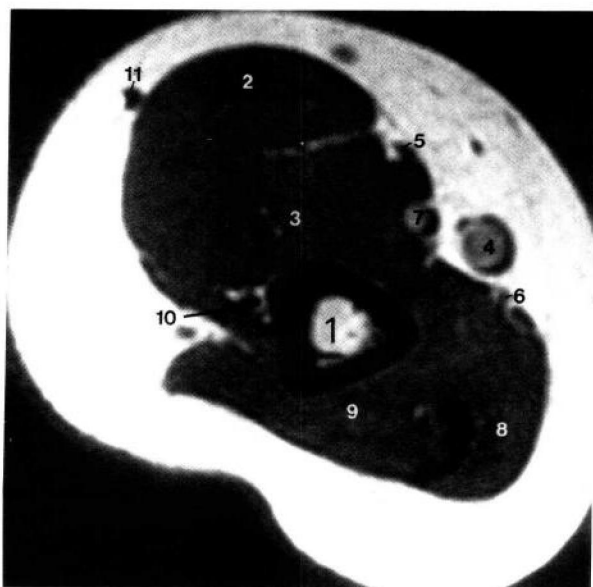

Lateral 外侧

SE 500/18

Medial 内侧

## License Plate Coil

1. humerus
2. biceps muscle
3. brachialis muscle
4. basilic vein
5. median nerve
6. ulnar nerve
7. triceps muscle
8. radial nerve

## 执照牌线圈

1. 肱骨
2. 二头肌
3. 肱肌
4. 贵要正中静脉
5. 正中神经
6. 尺神经
7. 三头肌
8. 桡神经



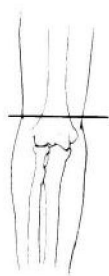

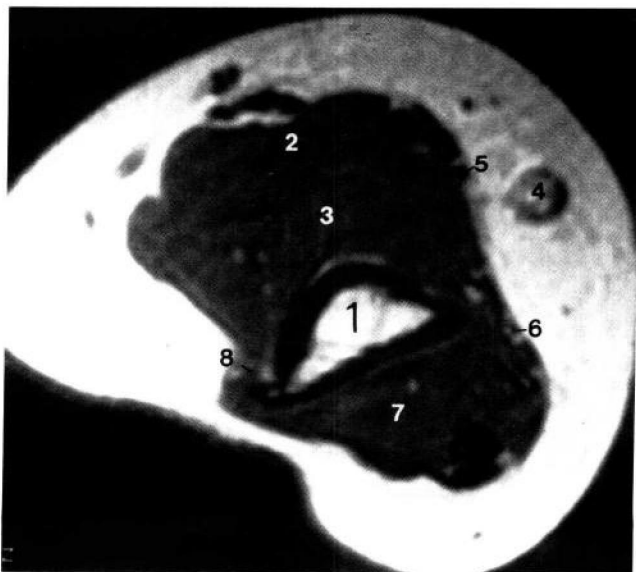

Lateral 外侧

SE 500/18

Medial 内侧

## License Plate Coil

1. humerus
2. deltoid muscle
3. biceps muscle
4. triceps muscle
5. posterior fat pad

## 执照牌线圈

1. 肱骨
2. 三角肌
3. 二头肌
4. 三头肌
5. 后侧脂肪垫



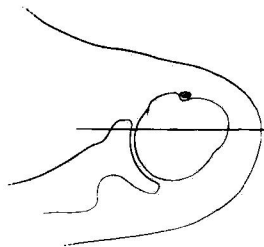

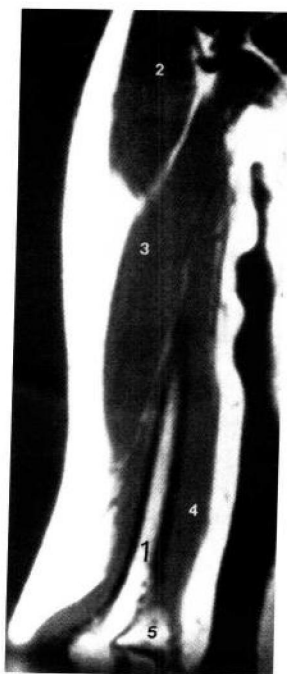

Lateral  
外侧

SE 500/11

Medial  
内侧

## License Plate Coil

1. humerus
2. deltoid muscle
3. biceps muscle
4. brachialis muscle
5. triceps muscle

## 执照牌线圈

1. 肱骨
2. 三角肌
3. 二头肌
4. 肱肌
5. 三头肌



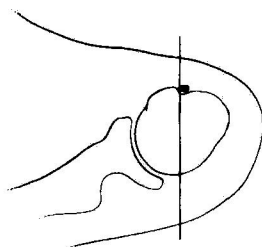

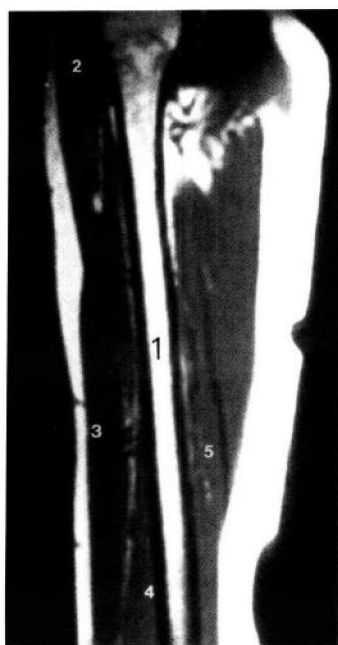

Anterior  
外侧

SE 500/18

Posterior  
内侧

## Extremity Coil

1. humerus
2. triceps muscle
3. triceps tendon
4. brachialis muscle
5. biceps muscle and tendon
6. brachial artery
7. median nerve
8. ulnar nerve
9. brachioradialis muscle
10. radial nerve

## 四肢线圈

1. 肱骨
2. 三头肌
3. 三头肌腱
4. 肱肌
5. 二头肌和肌腱
6. 肱动脉
7. 正中神经
8. 尺神经
9. 肱桡肌
10. 桡神经



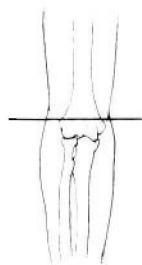

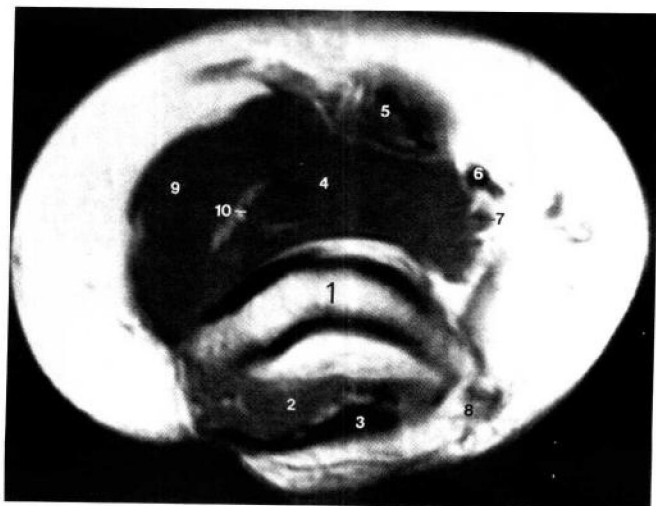

Lateral 外侧

SE 500/11

Medial 内侧

## Extremity Coil

1. olecranon
2. medial epicondyle
3. lateral epicondyle
4. ulnar nerve
5. pronator teres muscle
6. median nerve
7. brachialis muscle
8. brachioradialis muscle
9. radial nerve

## 四肢线圈

1. 鹰嘴
2. 内上髁
3. 外上髁
4. 尺神经
5. 旋前圆肌
6. 正中神经
7. 肱肌
8. 肱桡肌
9. 桡神经



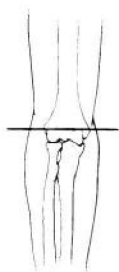

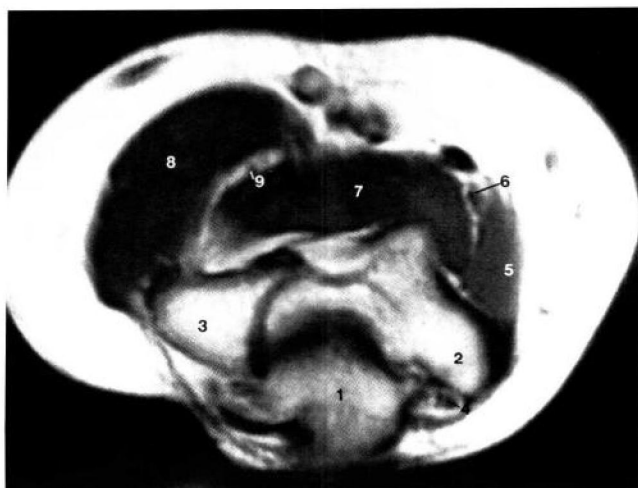

Lateral 外侧

SE 500/11

Medial 内侧

## Extremity Coil

1. radial head
2. ulna
3. anconeus muscle
4. extensor digitorum muscle
5. extensor carpi radialis longus muscle
6. brachioradialis muscle
7. brachialis muscle
8. radial nerve
9. biceps tendon
10. flexor digitorum profundus muscle
11. pronator teres muscle
12. ulnar nerve

## 四肢线圈

1. 桡骨头
2. 尺骨
3. 肘后肌
4. 指伸肌
5. 腕桡长伸肌
6. 肱桡肌
7. 肱肌
8. 桡神经
9. 二头肌腱
10. 指深屈肌
11. 旋前圆肌
12. 尺神经



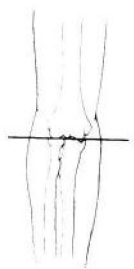

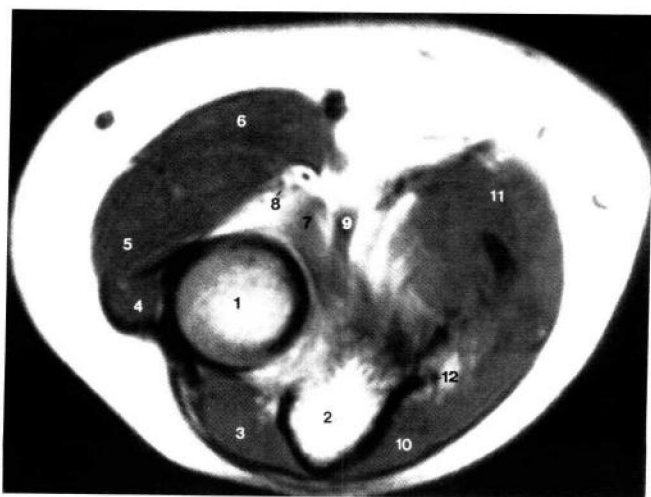

Lateral 外侧

SE 500/11

Medial 内侧

## Extremity Coil

1. radius
2. ulna
3. anconeus muscle
4. extensor carpi ulnaris muscle
5. extensor digitorum muscle
6. extensor carpi radialis longus muscle
7. deep radial nerve
8. supinator muscle
9. brachioradialis muscle
10. flexor carpi ulnaris muscle
11. flexor digitorum profundus muscle
12. ulnar nerve
13. flexor digitorum superficialis muscle
14. flexor carpi radialis muscle
15. pronator teres muscle
16. median nerve

## 四肢线圈

1. 桡骨
2. 尺骨
3. 肘后肌
4. 腕尺伸肌
5. 指伸肌
6. 腕桡长伸肌
7. 桡深神经
8. 旋后肌
9. 肱桡肌
10. 腕尺屈肌
11. 指深屈肌
12. 尺神经
13. 指浅屈肌
14. 腕桡屈肌
15. 旋前圆肌
16. 正中神经



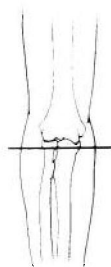

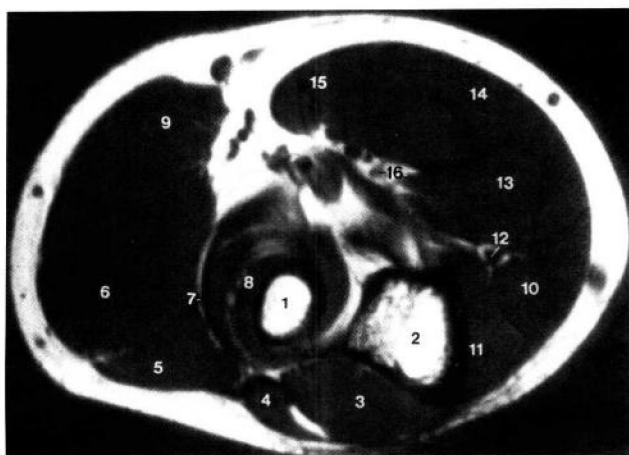

Lateral 外侧

SE 500/11

Medial 内侧

## Extremity Coil

1. radius
2. ulna
3. supinator muscle
4. extensor carpi ulnaris muscle
5. extensor digitorum muscle
6. deep radial nerve
7. extensor carpi radialis muscles
8. brachioradialis muscle
9. superficial radial nerve
10. pronator teres muscle
11. flexor carpi radialis muscle
12. flexor digitorum superficialis muscle
13. ulnar nerve
14. flexor carpi ulnaris muscle
15. flexor digitorum profundus muscle
16. median nerve

## 四肢线圈

1. 桡骨
2. 尺骨
3. 旋后肌
4. 腕尺伸肌
5. 指伸肌
6. 桡深神经
7. 腕桡伸肌
8. 肱桡肌
9. 桡浅神经
10. 旋前圆肌
11. 腕桡屈肌
12. 指浅屈肌
13. 尺神经
14. 腕尺屈肌
15. 指深屈肌
16. 正中神经



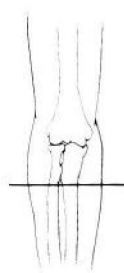

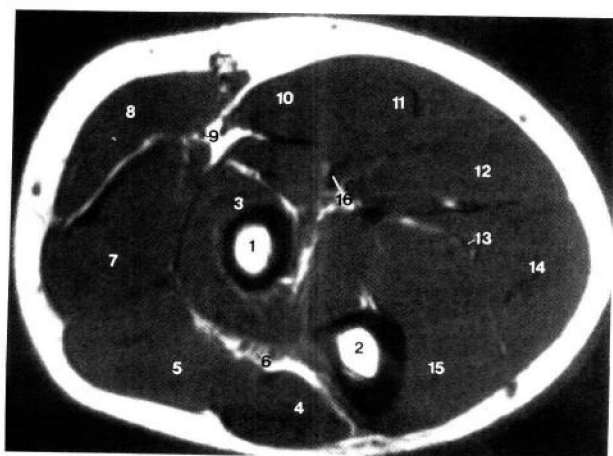

Lateral 外侧

SE 500/11

Medial 内侧

## Extremity Coil

1. trochlea
2. capitellum
3. radial head
4. ulna
5. radial tuberosity
6. brachialis muscle
7. brachioradialis muscle
8. supinator muscle
9. pronator teres muscle
10. flexor carpi radialis muscle
11. extensor carpi radialis longus muscle

## 四肢线圈

1. 滑车
2. 桡骨小头
3. 桡骨头
4. 尺骨
5. 桡骨结节
6. 肱肌
7. 肱桡肌
8. 旋后肌
9. 旋前圆肌
10. 腕桡屈肌
11. 腕桡长伸肌



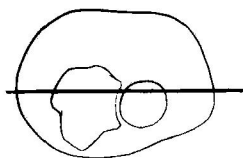

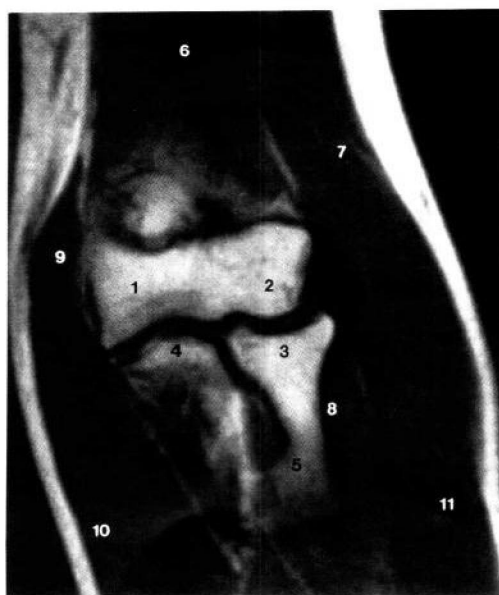

Lateral 外测

SE 500/11

Medial 内侧

## Extremity Coil

1. medial epicondyle
2. olecranon fossa
3. ulna
4. radial head
5. pronator teres muscle
6. palmaris longus muscle
7. brachioradialis muscle

## 四肢线圈

1. 内上髁
2. 鹰嘴窝
3. 尺骨
4. 桡骨头
5. 旋前圆肌
6. 掌长肌
7. 肱桡肌



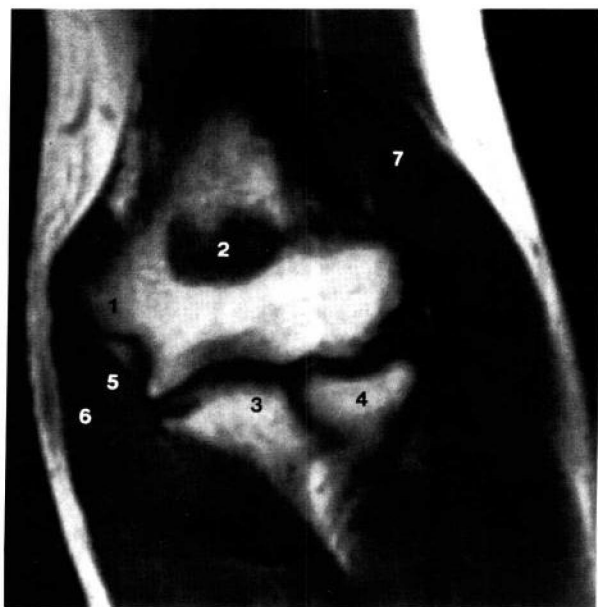

Medial 内侧

SE 500/11

Lateral 外侧

## Extremity Coil

1. triceps tendon
2. triceps muscle
3. trochlea
4. olecranon
5. posterior fat pad
6. brachialis muscle
7. biceps muscle

## 四肢线圈

1. 三头肌腱
2. 三头肌
3. 滑车
4. 鹰嘴
5. 后脂肪垫
6. 肱肌
7. 二头肌



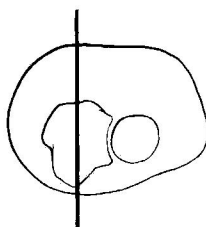

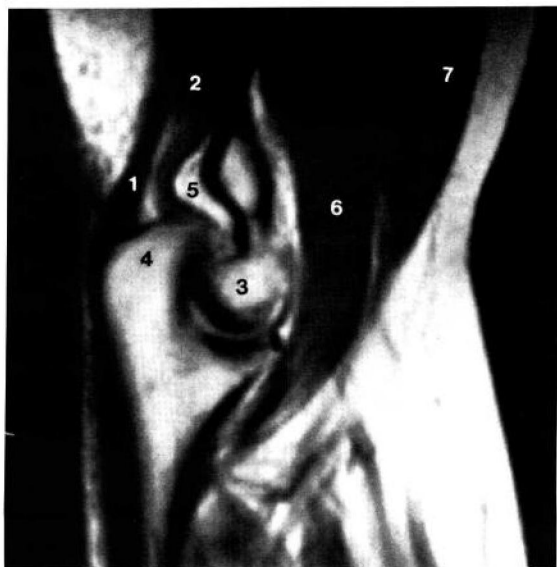

Posterior 后

SE 500 11

Anterior 前

## Extremity Coil

1. humerus
2. capitellum
3. radial head
4. posterior fat pad
5. triceps muscle
6. brachialis muscle
7. biceps muscle
8. supinator muscle
9. brachioradialis muscle

## 四肢线圈

1. 肱骨
2. 桡骨 头
3. 桡骨头
4. 后脂肪垫
5. 三头肌
6. 肱肌
7. 二头肌
8. 旋后肌
9. 肱桡肌



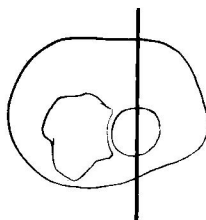

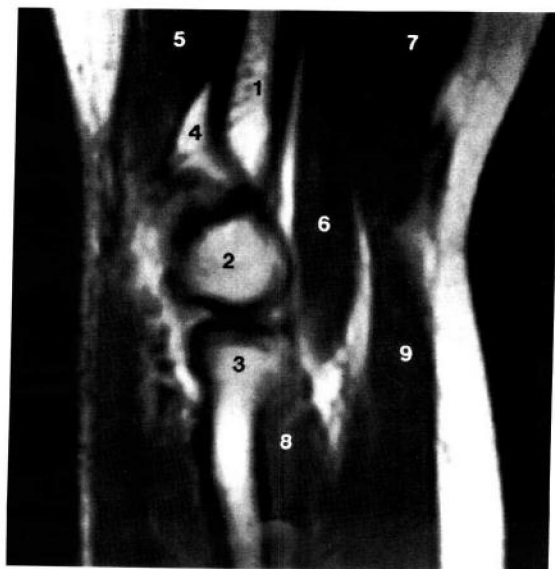

Posterior 后

SE 500 /11

Anterior 前

## Extremity Coil

1. radius
2. ulna
3. pronator teres muscle
4. flexor carpi radialis muscle
5. flexor digitorum superficialis muscle
6. ulnar nerve
7. flexor carpi ulnaris muscle
8. flexor digitorum profundus muscle
9. extensor carpi ulnaris muscle
10. extensor digitorum muscle
11. deep radial nerve
12. supinator muscle
13. median nerve
14. extensor carpi radialis muscle
15. brachioradialis muscle

## 四肢线圈

1. 桡骨
2. 尺骨
3. 旋前圆肌
4. 腕桡屈肌
5. 指浅屈肌
6. 尺神经
7. 腕尺屈肌
8. 指深屈肌
9. 腕尺伸肌
10. 指伸肌
11. 桡深神经
12. 旋后肌
13. 正中神经
14. 腕桡伸肌
15. 肱桡肌



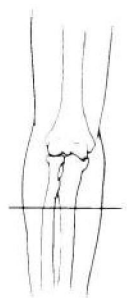

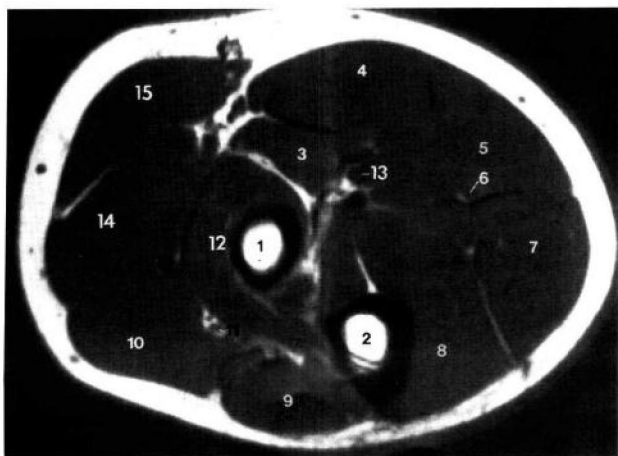

Lateral 外侧

SE 500/11

Medial 内侧

## Extremity Coil

1. radius
2. ulna
3. flexor carpi radialis muscle
4. palmaris longus muscle
5. flexor digitorum superficialis muscle
6. ulnar nerve
7. flexor carpi ulnaris muscle
8. flexor digitorum profundus muscle
9. interosseous membrane
10. extensor carpi ulnaris muscle
11. extensor digiti minimi muscle
12. extensor digitorum muscle
13. supinator muscle
14. median nerve
15. brachioradialis

## 四肢线圈

1. 桡骨
2. 尺骨
3. 腕桡屈肌
4. 掌长肌
5. 指浅屈肌
6. 尺神经
7. 腕尺屈肌
8. 指深屈肌
9. 骨间膜
10. 腕尺伸肌
11. 小指伸肌
12. 指伸肌
13. 旋后肌
14. 正中神经
15. 肱桡肌



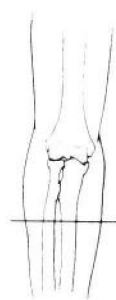

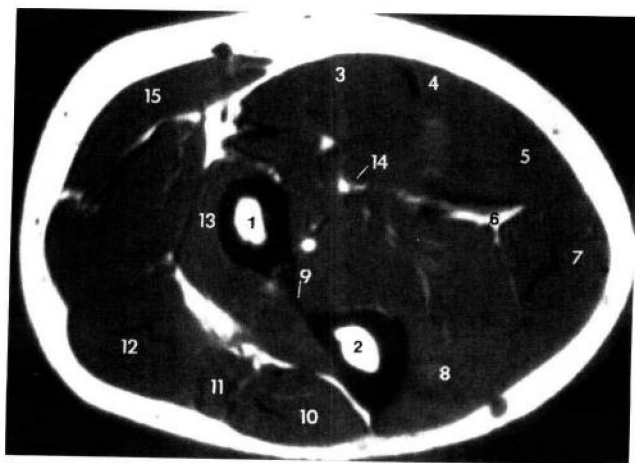

Lateral 外侧

SE 500/11

Medial 内侧

## Extremity Coil

1. radius
2. ulna
3. interosseous membrane
4. extensor carpi ulnaris muscle
5. extensor pollicis muscles
6. flexor digitorum profundus muscle
7. flexor pollicis longus muscle
8. median nerve

## 四肢线圈

1. 桡骨
2. 尺骨
3. 骨间膜
4. 腕尺伸肌
5. 拇伸肌
6. 指深屈肌
7. 拇长屈肌
8. 正中神经



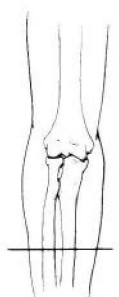

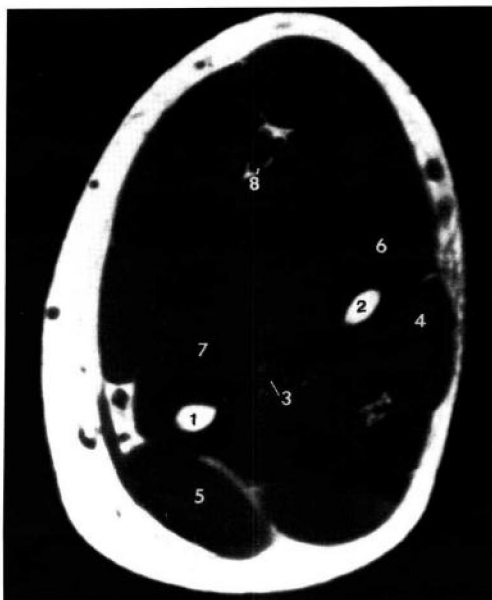

Lateral 外侧

SE 500/11

Medial 内侧

## Extremity Coil

1. radius
2. ulna
3. pronator quadratus muscle
4. flexor carpi ulnaris muscle
5. ulnar nerve
6. flexor digitorum profundus tendons
7. flexor pollicis longus tendon
8. flexor carpi radialis tendon
9. palmaris longus tendon
10. flexor digitorum superficialis tendons
11. extensor carpi ulnaris tendon
12. extensor digitorum and indicis tendons
13. extensor pollicis longus tendon
14. extensor carpi radialis brevis tendon
15. extensor carpi radialis longus tendon

## 四肢线圈

1. 桡骨
2. 尺骨
3. 旋前方肌
4. 腕尺屈肌
5. 尺神经
6. 指深屈肌腱
7. 拇长屈肌腱
8. 腕桡屈肌腱
9. 掌长肌腱
10. 指浅屈肌腱
11. 腕尺伸肌腱
12. 指和示指伸肌腱
13. 拇长伸肌腱
14. 腕桡短伸肌腱
15. 腕桡长伸肌腱



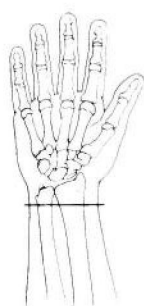

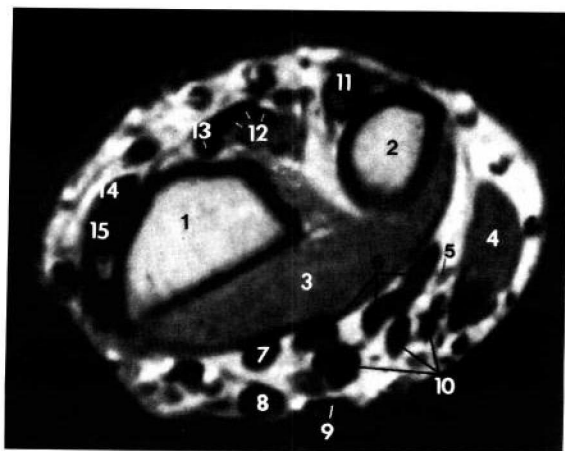

SE 2000/20

## Extremity Coil

1. radius
2. ulna
3. dorsal radial tubercle
4. flexor carpi ulnaris muscle
5. ulnar nerve
6. ulnar artery
7. flexor digitorum profundus tendons
8. flexor digitorum superficialis tendons
9. palmaris longus tendon
10. median nerve
11. flexor carpi radialis tendon
12. abductor pollicis longus tendon
13. extensor carpi radialis longus tendon
14. extensor carpi radialis brevis tendon
15. extensor pollicis longus tendon
16. extensor digitorum and indicis tendons
17. extensor carpi ulnaris tendon

## 四肢线圈

1. 桡骨
2. 尺骨
3. 桡背结节
4. 腕尺伸肌,
5. 尺神经
6. 尺动脉
7. 指深屈肌腱
8. 肌浅屈肌腱
9. 掌长肌腱
10. 正中神经
11. 腕桡屈肌腱
12. 拇长展肌腱
13. 腕桡长伸肌腱
14. 腕桡短伸肌腱
15. 拇长伸肌腱
16. 指和示指伸肌腱
17. 腕尺伸肌腱



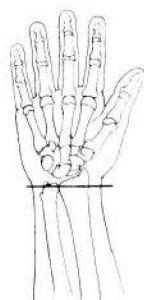

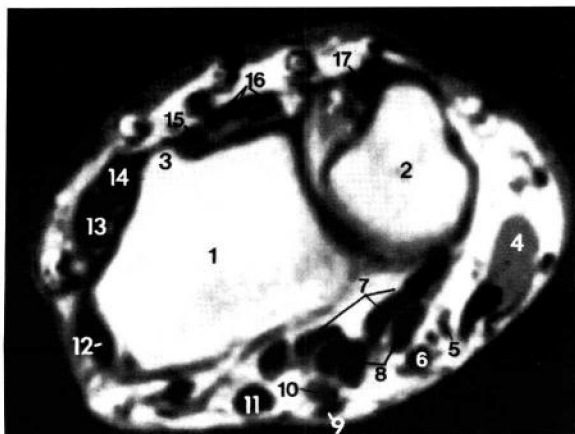

SE 2000/20

## Extremity Coil

1. pisiform
2. triquetrum
3. capitate
4. scaphoid
5. ulnar nerve
6. ulnar artery
7. flexor digitorum profundus tendons
8. median nerve
9. palmaris longus tendon
10. flexor carpi radialis tendon
11. flexor pollicis longus tendon
12. extensor carpi ulnaris tendon
13. extensor digitorum and indicis tendon
14. extensor carpi radialis brevis tendon
15. extensor carpi radialis longus and extensor pollicis longus tendons

## 四肢线圈

1. 豆状骨
2. 三角骨
3. 头状骨
4. 舟状骨
5. 尺神经
6. 尺动脉
7. 指深屈肌腱
8. 正中神经
9. 掌长肌腱
10. 腕桡屈肌腱
11. 拇长屈肌腱
12. 腕尺伸肌腱
13. 指和示指伸肌腱
14. 腕桡短伸肌腱
15. 腕桡长伸肌腱和拇长伸肌腱



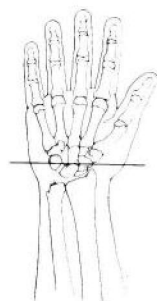

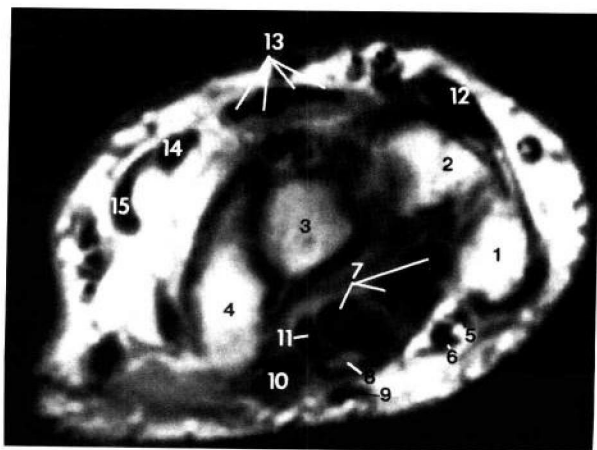

SE 2003/20

## Extremity Coil

1. 1st metacarpal base
2. trapezium
3. trapezoid
4. capitate
5. hamate
6. opponens pollicis muscle
7. abductor digiti minimi muscle
8. ulnar nerve
9. ulnar artery
10. flexor digitorum profundus tendons
11. flexor digitorum superficialis tendons
12. median nerve
13. extensor digiti minimi tendon
14. extensor digitorum and indicis tendons
15. extensor carpi radialis longus tendon

## 四肢线圈

1. 第1掌骨基底部
2. 大多角骨
3. 小多角骨
4. 头状骨
5. 钩状骨
6. 拇对掌肌
7. 小指展肌
8. 尺神经
9. 尺动脉
10. 指深屈肌腱
11. 指浅屈肌腱
12. 正中神经
13. 小指深肌腱
14. 指和示指伸肌腱
15. 腕桡长伸肌腱



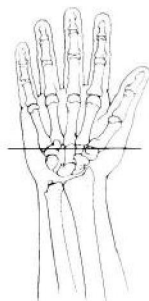

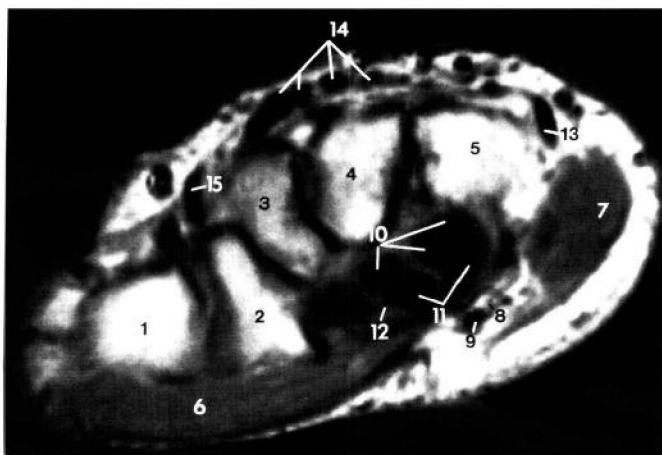

SE 2000/20

## Extremity Coil

1. 1st metacarpal head
- 2-5. 2nd-5th metacarpals
6. abductor digiti minimi muscle
7. opponens digiti minimi muscle
8. palmar aponeurosis
9. flexor digitorum profundus tendons
10. flexor digitorum superficialis tendons
11. abductor pollicis brevis and opponens pollicis muscles
12. flexor pollicis longus tendon
13. abductor pollicis muscle

Di. dorsal interosseous muscles

Pi. palmar interosseous muscles

## 四肢线圈

1. 第一掌骨头
- 2—5. 第2—第5掌骨
6. 小指展肌
7. 小指对掌肌
8. 掌腱膜
9. 指深屈肌腱
10. 指浅屈肌腱
11. 拇短展肌和拇对掌肌
12. 拇长屈肌腱
13. 拇展肌

Di. 背侧骨间肌

P. 掌侧骨间肌



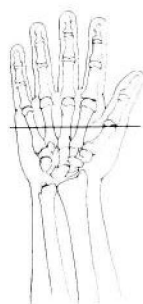

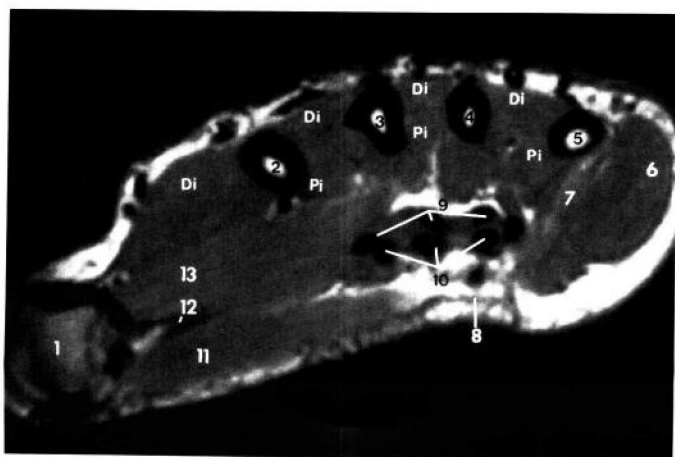

SE 2000/20

## Extremity Coil

1. 1st proximal phalanx
- 2-5. 2nd-5th metacarpals
6. abductor digiti minimi muscle
7. opponens digiti minimi muscle
8. flexor digitorum profundus tendons
9. flexor digitorum superficialis tendons
10. abductor pollicis muscle

Di. dorsal interosseous muscles  
Pi. palmar interosseous muscles

## 四肢线圈

1. 第1近侧指骨
- 2—5. 第2—第5掌骨
6. 小指展肌
7. 小指对掌肌
8. 指深屈肌
9. 指浅屈肌腱
10. 拇展肌

Di. 背侧骨间肌  
Pi. 掌侧骨间肌



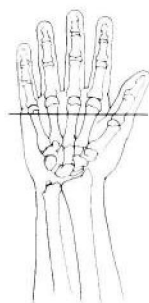

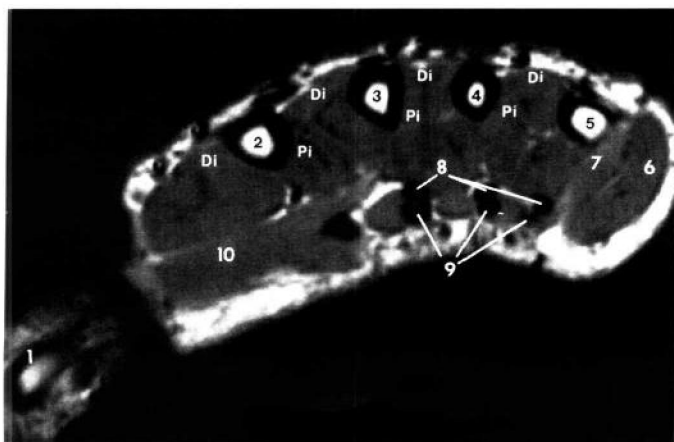

SE 2000 /20

## Extremity Coil

1. lumbrical muscles
- 2-5. 2nd-5th metacarpals
6. flexor digitorum profundus and superficialis tendons
7. abductor digit minimi muscle

Pi. palmar interosseous muscles

## 四肢线圈

1. 蚓状肌
- 2—5. 第2—第5掌骨
6. 指深和指浅屈肌腱
7. 小指展肌

Pi. 掌侧骨间肌



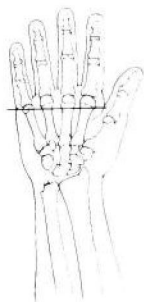

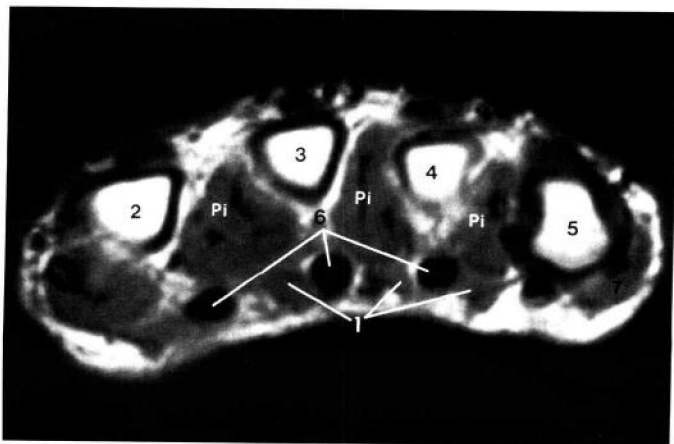

SE 2000/20

## Extremity Coil

1. flexor digitorum profundus and superficialis tendons
2. 2nd metacarpal
3. 3rd metacarpal
4. 4th metacarpal
5. 5th proximal phalanx
6. extensor tendons

## 四肢线圈

1. 指深和指浅屈肌腱
2. 第2掌骨
3. 第3掌骨
4. 第4掌骨
5. 第5近侧指骨
6. 伸肌腱



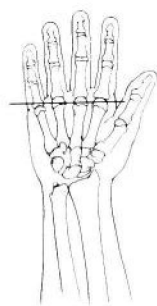

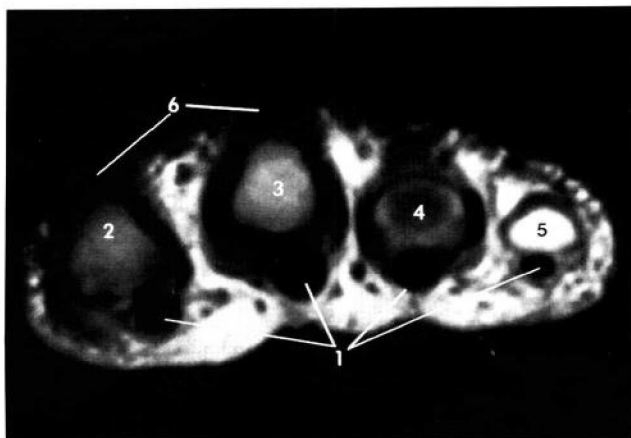

SE 2000 20

## Extremity Coil

1. radius
2. ulna
3. trapezoid
4. capitate
5. hamate
6. 2nd metacarpal base
7. 5th metacarpal
8. dorsal capsule 3rd metacarpophalangeal joint

Di. dorsal interosseous muscles

## 四肢线圈

1. 桡骨
2. 尺骨
3. 小多角骨
4. 头状骨
5. 钩状骨
6. 第2掌骨基部
7. 第5掌骨
8. 第3掌指关节背侧关节囊

Di. 背侧骨间肌



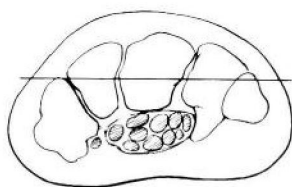

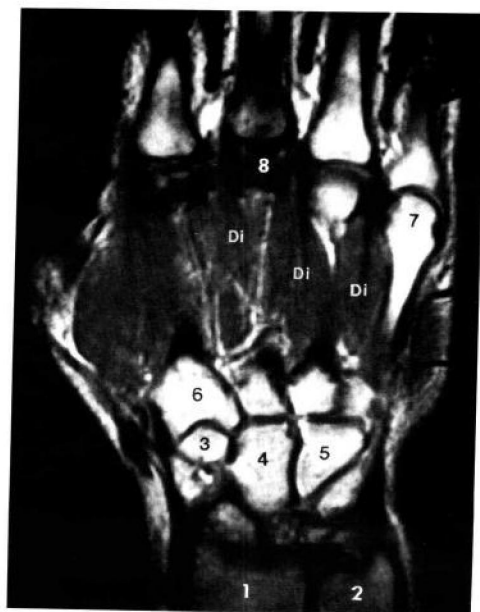

SE 2000/20

## Extremity Coil

1. scaphoid
2. lunate
3. triquetrum
4. trapezoid
5. capitate
6. hamate
7. 5th metacarpal
8. adductor pollicis muscle
9. triangular fibrocartilage
10. abductor digiti minimi muscle

## 四肢线圈

1. 舟状骨
2. 月状骨
3. 三角骨
4. 小多角骨
5. 头状骨
6. 钩状骨
7. 第5掌骨
8. 拇收肌
9. 三角纤维软骨
10. 小指展肌



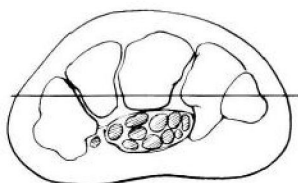

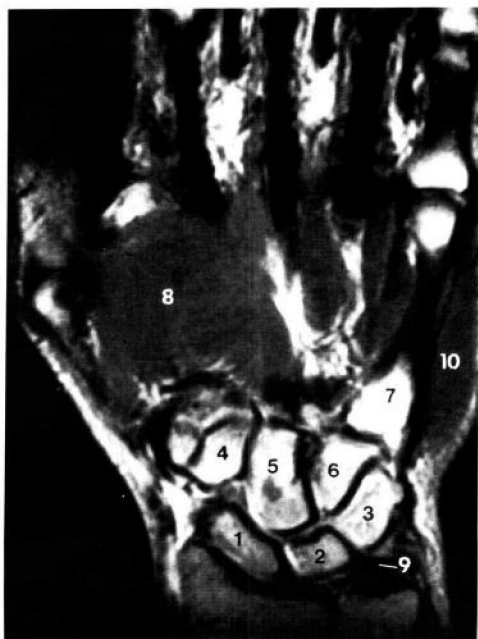

SE 2000/20

## Extremity Coil

1. 1st metacarpal
2. trapezium
3. scaphoid
4. flexor tendons
5. hook of hamate
6. flexor pollicis longus tendon
7. abductor digiti minimi muscle

## 四肢线圈

1. 第1掌骨
2. 大多角骨
3. 舟状骨
4. 屈肌腱
5. 钩状骨钩部
6. 拇长屈肌腱
7. 小指展肌



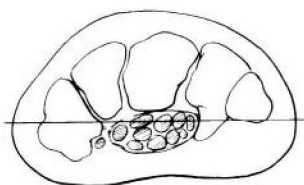

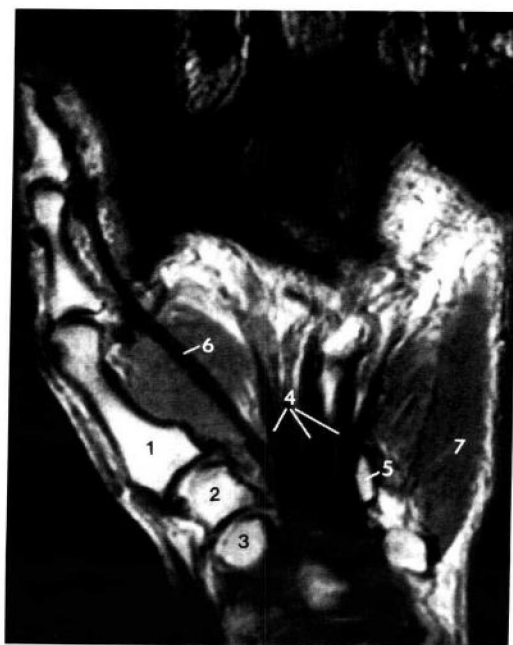

SE 2000/20

## Extremity Coil

1. 2nd metacarpal
2. trapezium
3. trapezoid
4. scaphoid
5. adductor pollicis muscle
6. flexor pollicis longus tendon
7. abductor pollicis brevis muscle

## 四肢线圈

1. 第2掌骨
2. 大多角骨
3. 小多角骨
4. 舟状骨
5. 拇收肌
6. 拇长屈肌腱
7. 拇短展肌



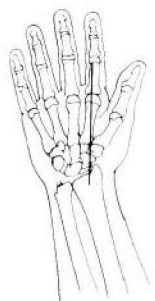

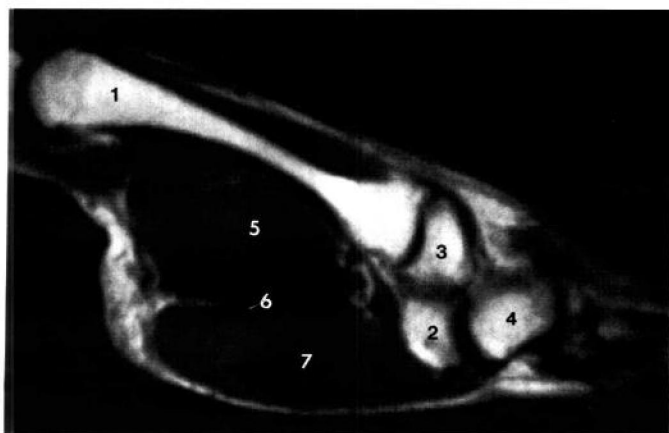

SE 2000/20

## Extremity Coil

1. radius
2. lunate
3. capitate
4. 3rd metacarpal
5. adductor pollicis muscle
6. dorsal interosseous muscle
7. palmar interosseous muscle

## 四肢线圈

1. 桡骨
2. 月状骨
3. 头状骨
4. 第3掌骨
5. 拇收肌
6. 背侧骨间肌
7. 掌侧骨间肌



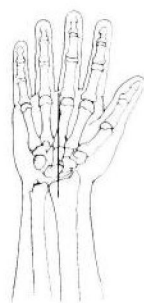

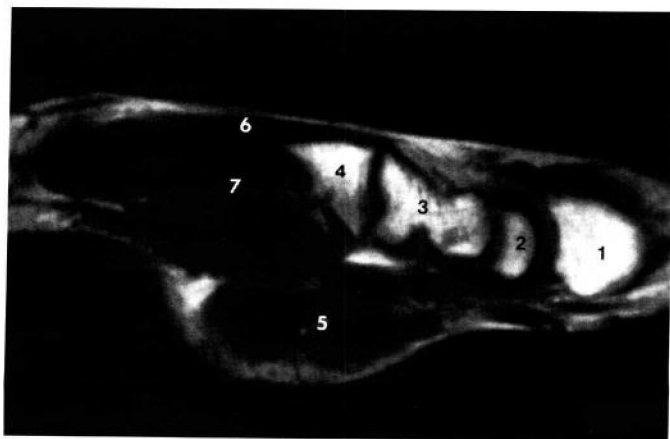

SE 2000/20

## Extremity Coil

1. radius
2. lunate
3. capitate
4. 3rd metacarpal
5. flexor tendon
6. palmar interosseous muscle
7. pronator quadratus muscle

## 四肢线圈

1. 桡骨
2. 月状骨
3. 头状骨
4. 第3掌骨
5. 屈肌腱
6. 掌侧骨间肌
7. 旋前方肌



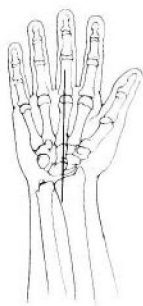

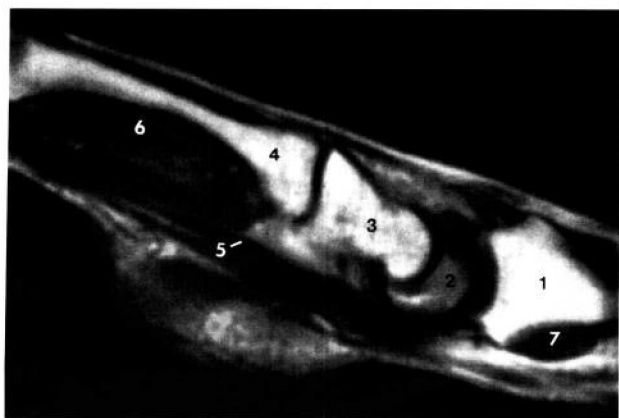

SE 2000/20

## Body Coil

1. rectus abdominis muscle
2. anterior ilium
3. iliacus muscle
4. psoas muscle
5. multifidus and iliocostalis  
lumborum muscles
6. sacroiliac joint
7. sacrum
8. gluteus maximus muscle
9. gluteus medius muscle

## 体线圈

1. 腹直肌
2. 髂骨前部
3. 髂肌
4. 腰大肌
5. 多裂肌和  
腰髂肋肌
6. 骶髂关节
7. 骶骨
8. 臀大肌
9. 臀中肌



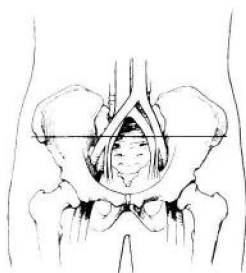

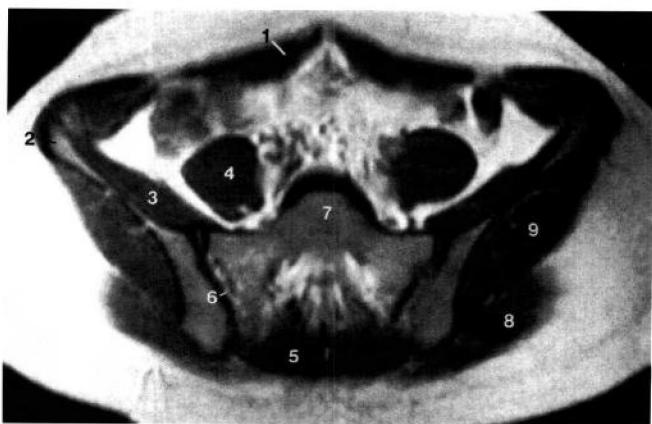

SE 500/20

## Body Coil

1. rectus abdominis muscle
2. iliopsoas muscle
3. ilium
4. gluteus maximus muscle
5. gluteus medius muscle
6. gluteus minimus muscle
7. transverse abdominis muscle

## 体线圈

1. 腹直肌
2. 髂腰肌
3. 髌骨
4. 臀大肌
5. 臀中肌
6. 臀小肌
7. 腹横肌



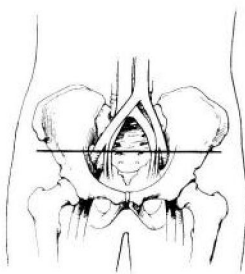

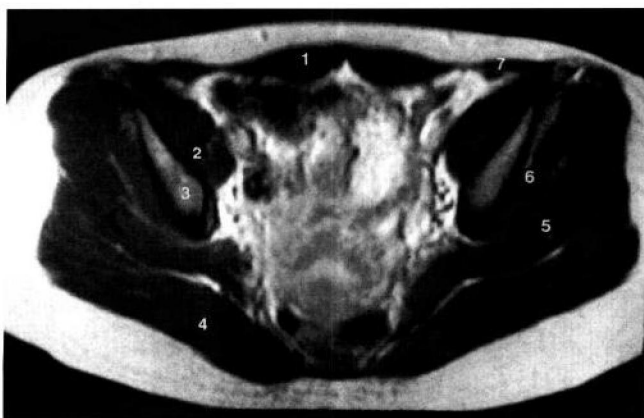

SE 500/20

## Body Coil

1. rectus abdominis muscle
2. iliopsoas muscle
3. anterior inferior iliac spine
4. acetabulum
5. gluteus minimus muscle
6. gluteus maximus muscle
7. gluteus medius muscle
8. sartorius muscle
9. external iliac vessels

## 体线圈

1. 腹直肌
2. 髂腰肌
3. 髂前下棘
4. 髋臼
5. 臀小肌
6. 臀大肌
7. 臀中肌
8. 缝匠肌
9. 髂外血管



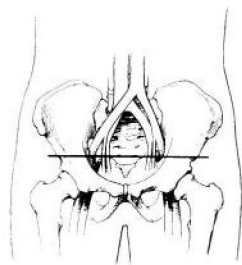

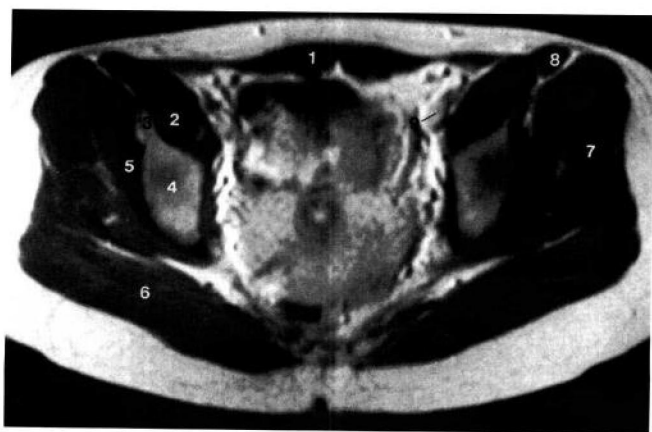

SE 500/20

## Body Coil

1. femoral artery and vein
2. iliopsoas muscle
3. sartorius muscle
4. tensor fascia lata
5. rectus femoris muscle
6. gluteus maximus muscle
7. obturator internus muscle
8. ischium
9. sciatic nerve
10. gemellus inferior muscle
11. greater trochanter
12. femoral head
13. bladder

## 体线圈

1. 股动脉和静脉
2. 髂腰肌
3. 缝匠肌
4. 阔筋膜张肌
5. 股直肌
6. 臀大肌
7. 闭孔内肌
8. 坐骨
9. 坐骨神经
10. 下孖肌
11. 大转子
12. 股骨头
13. 膀胱



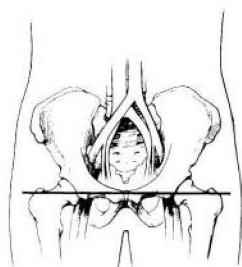

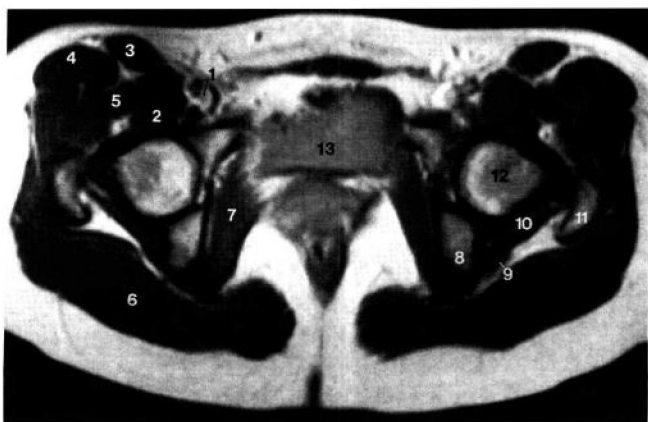

SE 500/20

## Body Coil

1. pectineus muscle
2. femoral artery and vein
3. sartorius muscle
4. tensor fascia lata
5. rectus femoris muscle
6. femoral neck
7. gluteus maximus muscle
8. ischial tuberosity
9. obturator internus muscle
10. obturator externus muscle
11. vastus intermedius muscle
12. vastus lateralis muscle
13. sciatic nerve

## 体线圈

1. 耻骨肌
2. 股动脉和静脉
3. 缝匠肌
4. 阔筋膜张肌
5. 股直肌
6. 股骨颈
7. 臀大肌
8. 坐骨结节
9. 闭孔内肌
10. 闭孔外肌
11. 股中肌
12. 股外侧肌
13. 坐骨神经



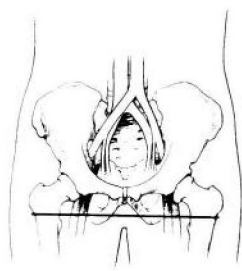

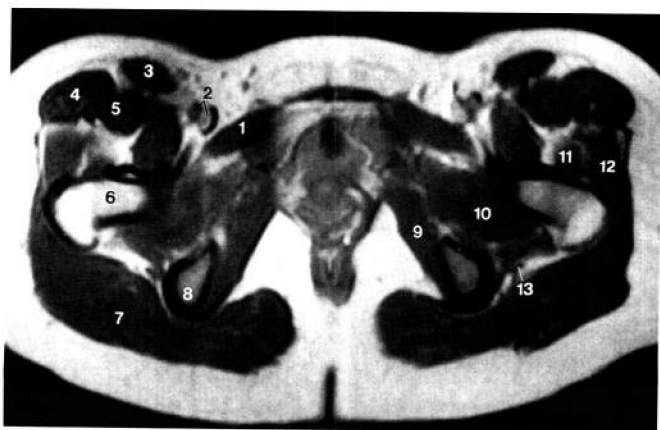

SE 500/20

## Body Coil

1. pubic symphysis
2. iliacus muscle
3. tensor fascia lata
4. iliopsoas muscle
5. femoral artery and vein,  
and branch vessels
6. gluteus minimus muscle
7. gluteus medius muscle
8. pectineus muscle
9. adductor longus muscle
10. vastus intermedius  
muscle
11. vastus lateralis muscle

## 体线圈

1. 耻骨联合
2. 髂肌
3. 阔筋膜张肌
4. 髂腰肌
5. 股动脉和静脉  
及分支血管
6. 臀小肌
7. 臀中肌
8. 耻骨肌
9. 长收肌
10. 股中间肌
11. 股外侧肌



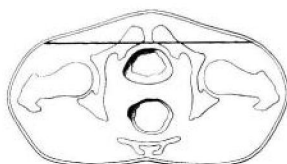

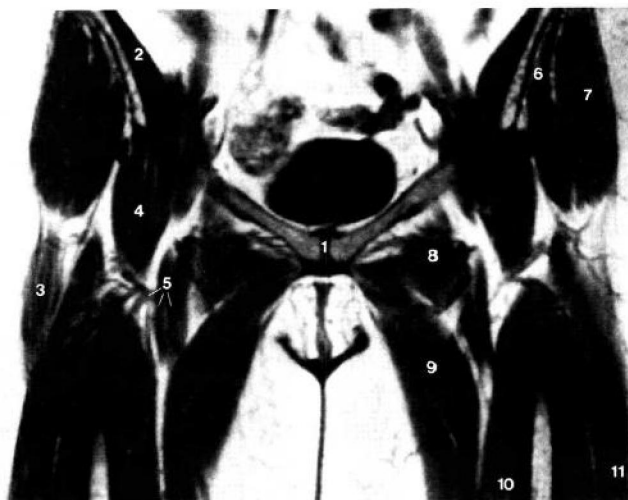

SE 500/20

# Body Coil

1. iliacus muscle
2. gluteus minimus muscle
3. obturator internus muscle
4. obturator externus muscle
5. vastus lateralis muscle
6. greater trochanter
7. adductor muscle
8. gracilis muscle
9. bladder

# 体线圈

1. 髂肌
2. 臀小肌
3. 闭孔内肌
4. 闭孔外肌
5. 股外侧肌
6. 大转子
7. 收肌
8. 股薄肌
9. 膀胱



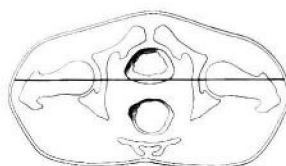

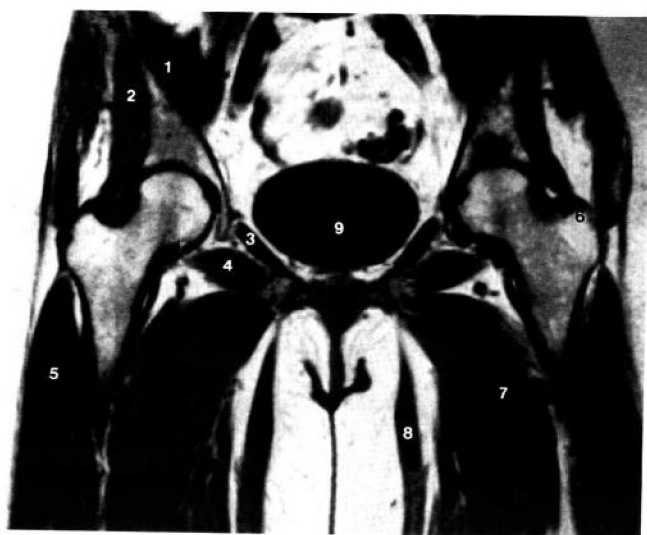

SE 500/20

## Body Coil

1. sacroiliac joint
2. posterior acetabulum
3. quadratus femoris muscle
4. biceps femoris muscle
5. semitendinosus muscle
6. semimembranosus muscle
7. tensor fascia lata
8. gluteus maximus muscle
9. rectum

## 体线圈

1. 骶髂关节
2. 后髋臼
3. 股方肌
4. 股二头肌
5. 半腱肌
6. 半膜肌
7. 阔筋膜张肌
8. 臀大肌
9. 直肠



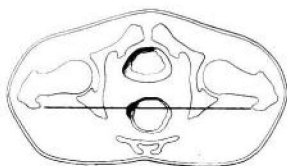

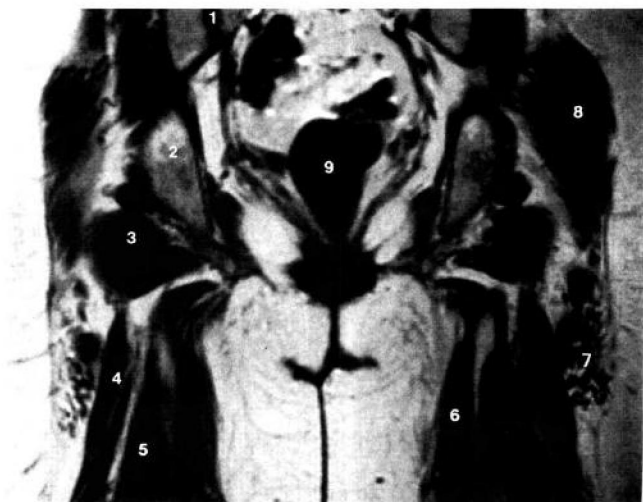

SE 500/20

# Body Coil

1. rectus abdominis muscle
2. iliopsoas muscle
3. gluteus maximus muscle
4. ilium
5. ischial tuberosity
6. obturator externus muscle
7. rectus femoris muscle
8. superficial femoral artery and vein
9. ligamentum teres
10. adductor muscle
11. semimembranosus and semitendinosus muscles

# 体线圈

1. 腹直肌
2. 髂腰肌
3. 臀大肌
4. 髌骨
5. 坐骨结节
6. 闭孔外肌
7. 股直肌
8. 股浅动脉和静脉
9. 圆韧带
10. 收肌
11. 半膜肌和半腱肌



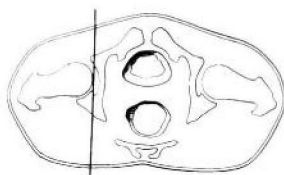

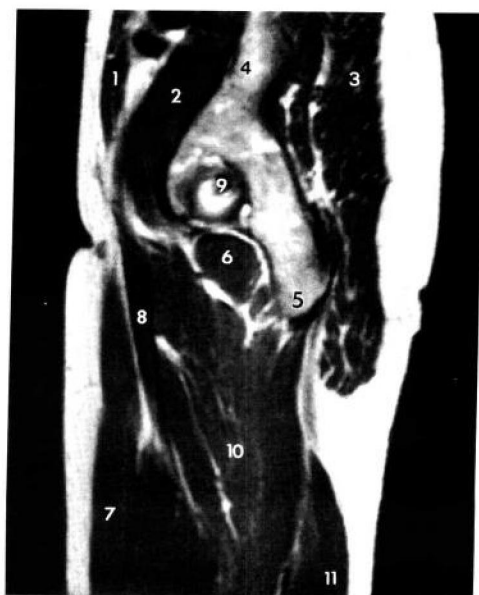

SE 500/20

## Body Coil

1. iliopsoas muscle
2. acetabulum
3. femoral head
4. rectus femoris muscle
5. sartorius muscle
6. hamstring tendon origins
7. gluteus maximus muscle
8. semitendinosus muscle
9. adductor magnus muscle
10. obturator externus muscle
11. vastus intermedius muscle

## 体线圈

1. 髂腰肌
2. 髋臼
3. 股骨头
4. 股直肌
5. 缝匠肌
6. 腘绳肌腱起点
7. 臀大肌
8. 半腱肌
9. 大收肌
10. 闭孔外肌
11. 股中间肌



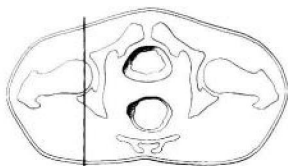

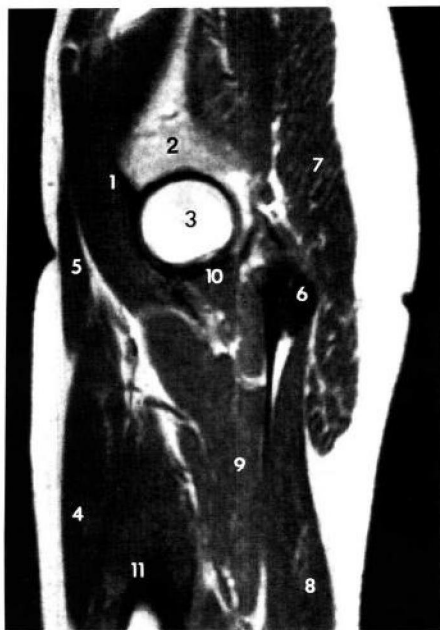

SE 500/20

## Body Coil

1. femur
2. gluteus maximus muscle
3. gluteus medius muscle
4. gluteus minimus muscle
5. quadratus femoris muscle
6. rectus femoris muscle
7. vastus intermedius muscle
8. vastus lateralis muscle

## 体线圈

1. 股骨
2. 臀大肌
3. 臀中肌
4. 臀小肌
5. 股方肌
6. 股直肌
7. 股中间肌
8. 股外侧肌



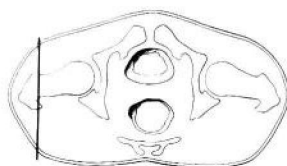

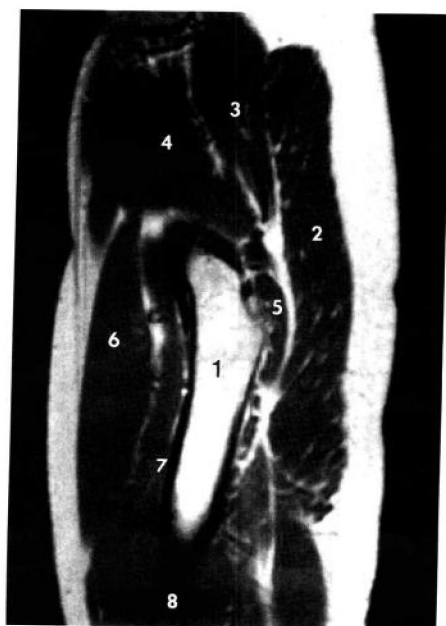

SE 500, 20

## Body Coil

1. saphenous veins
2. adductor longus muscle
3. gracilis muscle
4. adductor brevis muscle
5. adductor magnus muscle
6. semitendinosus muscle
7. gluteus maximus muscle
8. vastus lateralis muscle
9. vastus intermedius muscle
10. pectineus muscle
11. tensor fascia lata
12. rectus femoris
13. deep femoral artery and vein, and superficial femoral artery and vein
14. sartorius muscle

## 体线圈

1. 隐静脉
2. 长收肌
3. 股薄肌
4. 短收肌
5. 大收肌
6. 半腱肌
7. 臀大肌
8. 股外侧肌
9. 股中间肌
10. 耻骨肌
11. 阔筋膜张肌
12. 股直肌
13. 股深动脉和静脉与股浅动脉和静脉
14. 缝匠肌



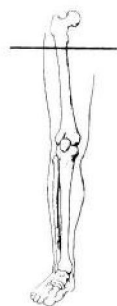

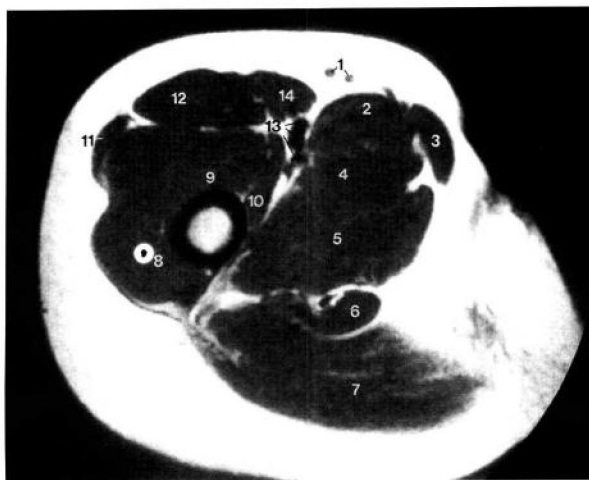

SE 500/20

## Body Coil

1. sartorius muscle
2. superficial femoral artery and vein
3. saphenous veins
4. adductor longus muscle
5. gracilis muscle
6. deep femoral artery and vein
7. adductor brevis muscle
8. adductor magnus muscle
9. semitendinosus muscle
10. medial fascia
11. sciatic nerve
12. gluteus maximus muscle
13. biceps femoris muscle
14. vastus lateralis muscle

15. vastus intermedius and medialis muscles
16. rectus femoris muscle

## 体线图

1. 缝匠肌
2. 股浅动脉和静脉
3. 隐静脉
4. 长收肌
5. 股薄肌
6. 股深动脉和静脉
7. 短收肌
8. 大收肌
9. 半腱肌
10. 内阔筋膜
11. 坐骨神经
12. 臀大肌
13. 股二头肌
14. 股外侧肌
15. 股中间肌
16. 股直肌



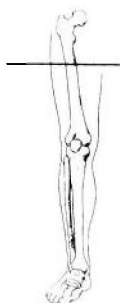

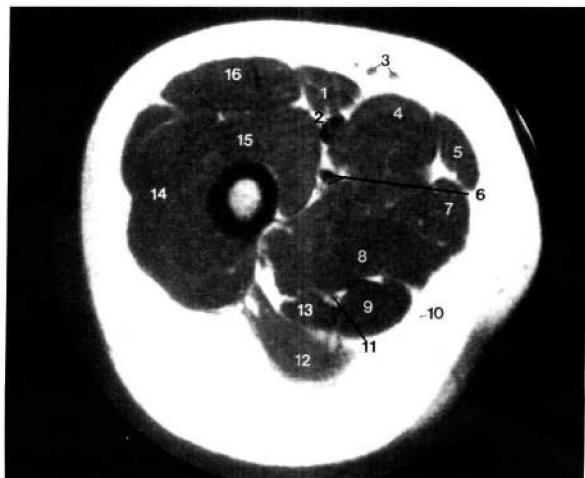

Lateral 外侧

SE 500 /20

Medial 内侧

## Body Coil

1. rectus femoris muscle
2. vastus medialis muscle
3. sartorius muscle
4. greater saphenous vein
5. superficial femoral artery and vein
6. adductor longus muscle
7. adductor magnus muscle
8. gracilis muscle
9. semimembranosus muscle
10. semitendinosus muscle
11. biceps femoris (long head)
12. sciatic nerve
13. biceps femoris (short head)
14. vastus lateralis muscle
15. vastus intermedius muscle

## 体线圈

1. 股直肌
2. 股内侧肌
3. 缝匠肌
4. 大隐静脉
5. 股浅动脉和静脉
6. 长收肌
7. 大收肌
8. 股薄肌
9. 半膜肌
10. 半腱肌
11. 股二头肌(长头)
12. 坐骨神经
13. 股二头肌(短头)
14. 股外侧肌
15. 股中间肌



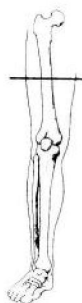

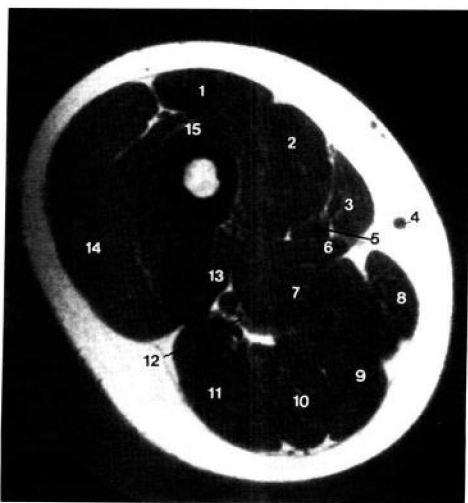

Lateral 外侧

SE 500/20

Medial 内侧

## Body Coil

1. gluteus maximus muscle
2. ischial tuberosity
3. tendon for hamstring muscles
4. biceps femoris muscle
5. femoral artery
6. gracilis muscle
7. biceps femoris tendon

## 体线圈

1. 臀大肌
2. 坐骨结节
3. 腘绳肌腱
4. 股二头肌
5. 股动脉
6. 股薄肌
7. 股二头肌腱



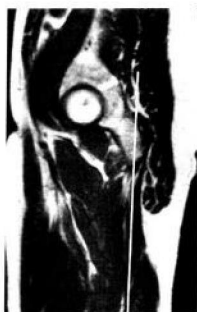

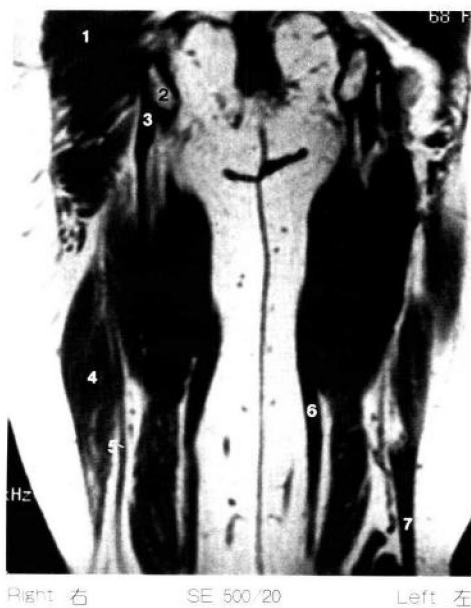

## Body Coil

1. right femur
2. left femur
3. iliotibial tract
4. iliotibial band
5. vastus intermedius muscle
6. gracilis muscle
7. obturator internus muscle
8. obturator externus muscle
9. adductor muscle

## 体线圈

1. 右股骨
2. 左股骨
3. 髂胫束
4. 髂胫带
5. 股中间肌
6. 股薄肌
7. 闭孔内肌
8. 闭孔外肌
9. 收肌



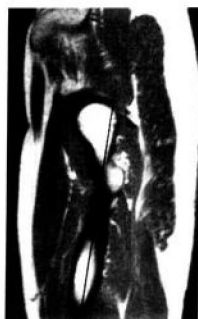

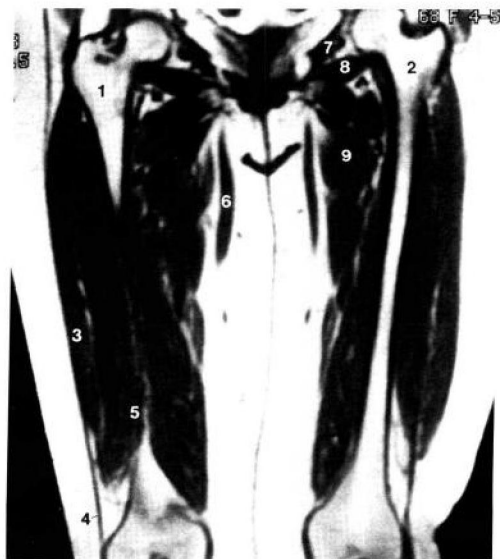

Right 右

SE 500/20

Left 左

## Extremity Coil

1. quadriceps tendon
2. vastus medialis muscle
3. sartorius muscle
4. greater saphenous vein
5. gracilis muscle
6. semimembranosus muscle
7. semitendinosus muscle
8. popliteal artery and vein
9. tibial nerve
10. biceps femoris muscle
11. vastus lateralis muscle

## 四肢线圈

1. 股四头肌腱
2. 股内肌
3. 缝匠肌
4. 大隐静脉
5. 股薄肌
6. 半膜肌
7. 半腱肌
8. 腘动脉和静脉
9. 胫神经
10. 股二头肌
11. 股外侧肌



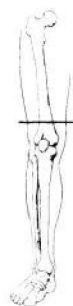

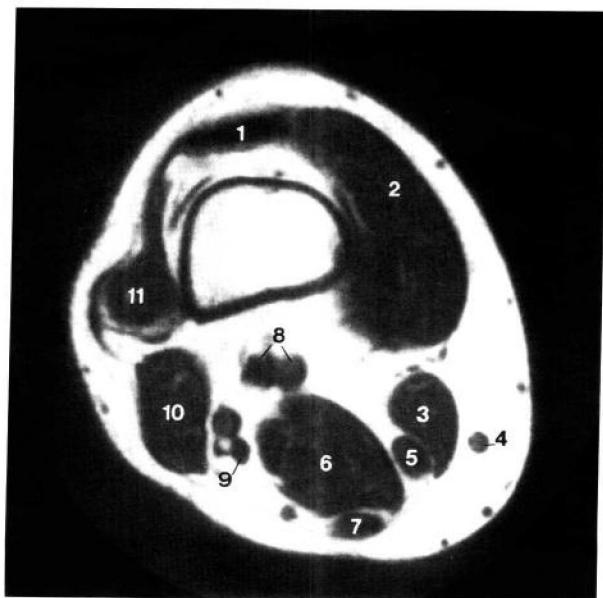

Lateral 外侧

SE 500/20

Medial 内侧

## Extremity Coil

1. patella
2. medial retinaculum
3. medial collateral ligament
4. sartorius muscle
5. greater saphenous vein
6. gracilis tendon
7. semitendinosus muscle
8. semimembranosus muscle
9. gastrocnemius muscle (medial)
10. popliteal artery and vein
11. tibial nerve
12. gastrocnemius muscle (lateral)
13. biceps femoris muscle and tendon
14. lateral retinaculum

## 四肢线圈

1. 髌骨
2. 内侧支持带
3. 内侧副韧带
4. 缝匠肌
5. 大隐静脉
6. 股薄肌
7. 半腱肌
8. 半膜肌
9. 腓肠肌(内侧)
10. 腘动脉和静脉
11. 胫神经
12. 腓肠肌(外侧)
13. 股二头肌和肌腱
14. 外侧支持带



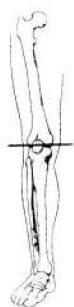

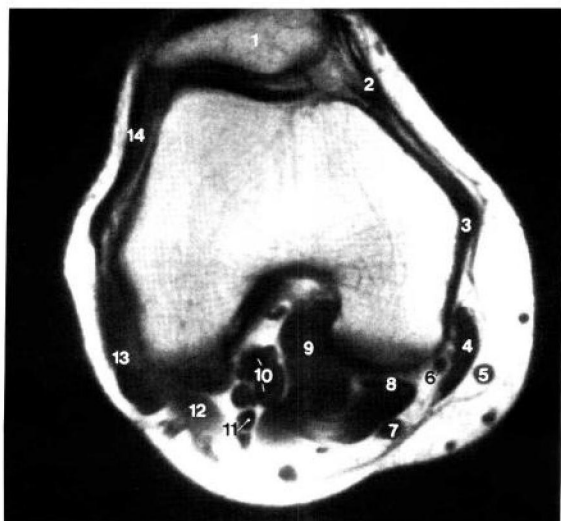

Lateral 外侧

SE 500/20

Medial 内侧

## Extremity Coil

1. patellar tendon
2. medial collateral ligament
3. sartorius muscle and tendon
4. gracilis tendon
5. semimembranosus tendon
6. semitendinosus tendon
7. gastrocnemius muscle (medial)
8. popliteal artery
9. tibial nerve
10. gastrocnemius muscle (lateral)
11. common peroneal nerve
12. biceps femoris tendon
13. lateral collateral ligament
14. lateral meniscus

## 四肢线圈

1. 髌腱
2. 内侧副韧带
3. 缝匠肌和肌腱
4. 肌薄肌腱
5. 半膜肌腱
6. 半腱肌腱
7. 腓肠肌(内侧)
8. 腓动脉
9. 胫神经
10. 腓肠肌(外侧)
11. 腓总神经
12. 肌二头肌腱
13. 外侧副韧带
14. 外侧半月板



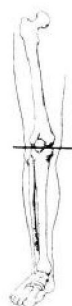

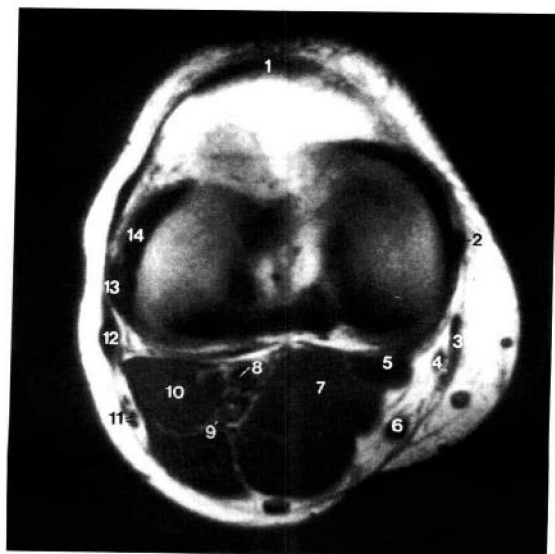

Lateral 外侧

SE 500/20

Medial 内侧

## Extremity Coil

1. patellar tendon
2. tibia
3. greater saphenous vein
4. semitendinosus tendon
5. gastrocnemius muscle (medial)
6. small saphenous vein
7. gastrocnemius muscle (lateral)
8. biceps femoris tendon

## 四肢线圈

1. 髌腱
2. 胫骨
3. 大隐静脉
4. 半腱肌腱
5. 腓肠肌(内侧)
6. 小隐静脉
7. 腓肠肌(外侧)
8. 股二头肌腱



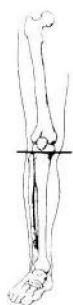

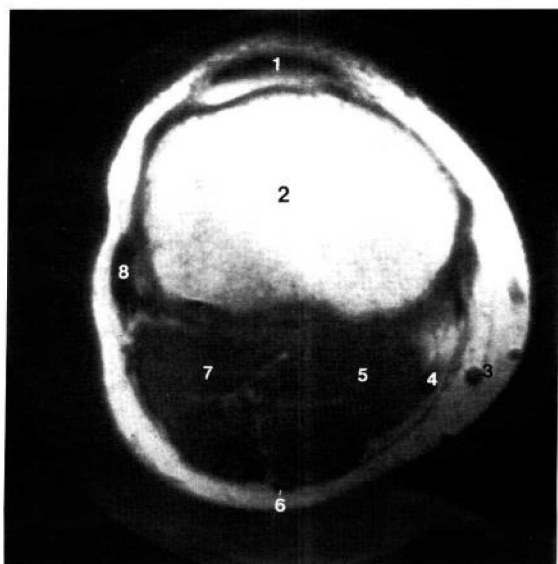

Lateral 外侧

SE 500/20

Medial 内侧

## Extremity Coil

1. fibula
2. tibia
3. popliteus muscle
4. greater saphenous vein
5. gastrocnemius muscle (medial)
6. small saphenous vein
7. gastrocnemius muscle (lateral)
8. biceps femoris tendon

## 四肢线圈

1. 腓骨
2. 胫骨
3. 腓肌
4. 大隐静脉
5. 腓肠肌(内侧)
6. 小隐静脉
7. 腓肠肌(外侧)
8. 股二头肌腱



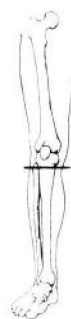

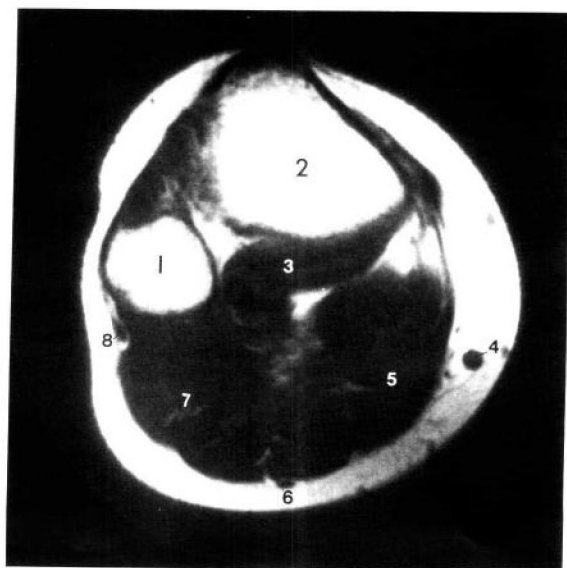

Lateral 外侧

SE 500 20

Medial 内侧

## Extremity Coil

1. lateral gastrocnemius muscle
2. biceps femoris muscle
3. fibular head
4. soleus muscle
5. medial gastrocnemius muscle
6. medial femoral condyle
7. superior geniculate vessels
8. popliteal artery

## 四肢线圈

1. 外侧腓肠肌
2. 股二头肌
3. 腓骨头
4. 比目鱼肌
5. 内侧腓肠肌
6. 内侧股骨髁
7. 膝上血管
8. 腘动脉



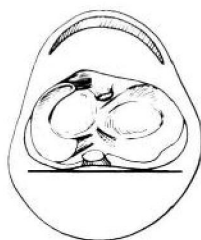

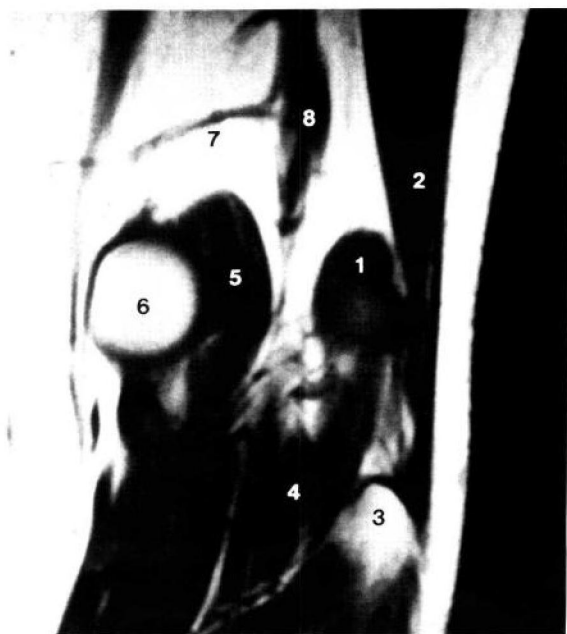

Medial 内侧

SE 500/20

Lateral 外侧

## Extremity Coil

1. medial femoral condyle
2. medial head  
gastrocnemius muscle
3. ligament of Wrisberg
4. lateral femoral condyle
5. biceps femoris muscle
6. biceps femoris tendon
7. fibular head
8. popliteus muscle
9. posterior cruciate ligament
10. semimembranosus tendon
11. gastrocnemius muscle  
(medial)

## 四肢线圈

1. 股骨内髁
2. 腓肠肌内侧头
3. Wrisberg 韧带  
(半月板股骨韧带后支)
4. 股骨外髁
5. 股二头肌
6. 股二头肌腱
7. 腓骨头
8. 腓肌
9. 膝后交叉韧带
10. 半膜肌腱
11. 腓肠肌(内侧)



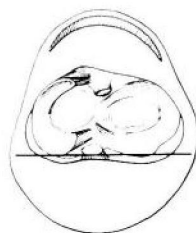

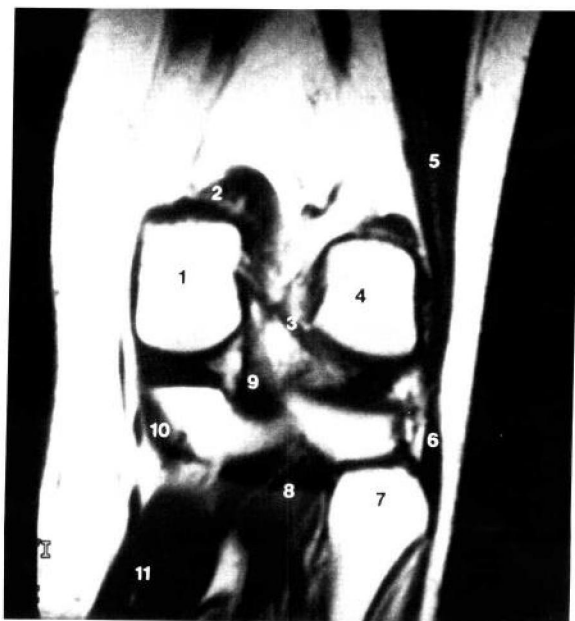

Medial 内侧

SE 500/20

Lateral 外侧

## Extremity Coil

1. medial collateral ligament
2. medial femoral condyle
3. posterior cruciate ligament
4. anterior cruciate ligament
5. lateral meniscus
6. iliotibial tract
7. peroneus longus muscle

## 四肢线圈

1. 内侧副韧带
2. 股骨内髁
3. 膝后交叉韧带
4. 膝前交叉韧带
5. 外侧半月板
6. 髂胫束
7. 腓骨长肌



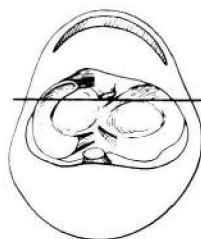

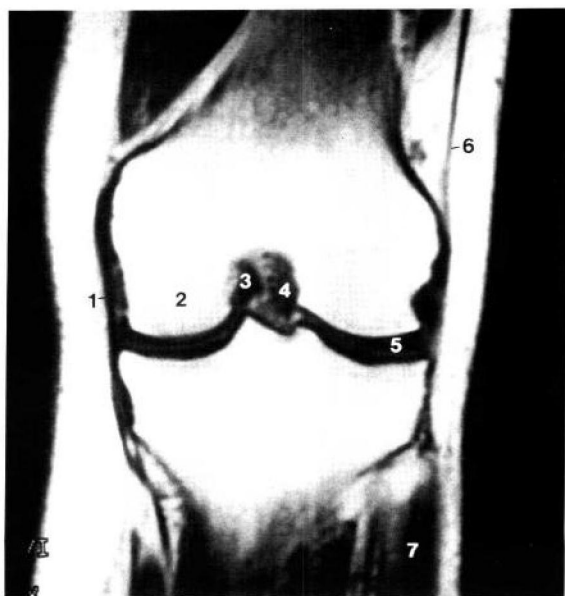

Medial 内侧

SE 500/20

Lateral 外侧

## Extremity Coil

1. lateral femoral condyle
2. lateral head of gastrocnemius muscle
3. popliteal tendon
4. lateral meniscus
5. fibular head
6. soleus muscle
7. extensor digitorum longus muscle

## 四肢线圈

1. 股骨外髁
2. 腓肠肌外侧头
3. 腓肌腱
4. 外侧半月板
5. 腓骨头
6. 比目鱼肌
7. 指长伸肌



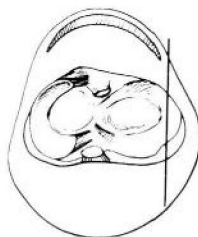

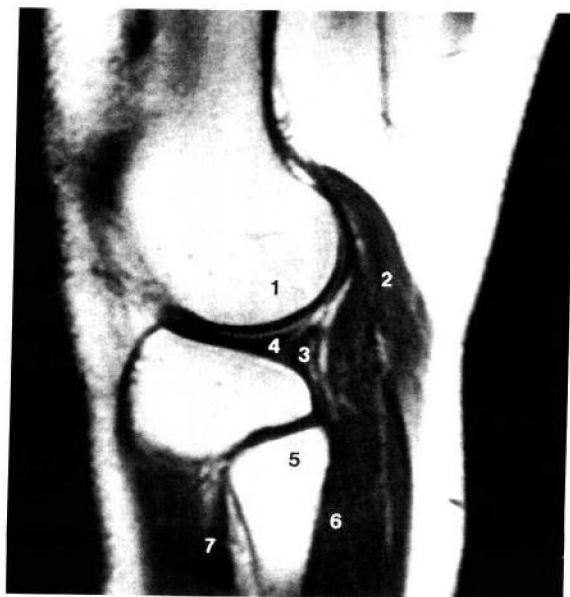

Medial 内侧

SE 500/20

Lateral 外侧

## Extremity Coil

1. patellar tendon
2. patella
3. quadriceps tendon
4. gastrocnemius muscle
5. posterior cruciate ligament
6. anterior cruciate ligament
7. infrapatellar fat
8. popliteus muscle
9. soleus muscle

## 四肢关节

1. 髌腱
2. 髌骨
3. 股四头肌腱
4. 腓肠肌
5. 膝后交叉韧带
6. 膝前交叉韧带
7. 髌下脂肪
8. 腓肌
9. 比目鱼肌



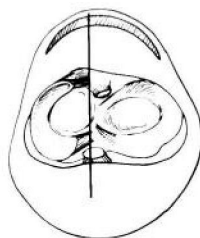

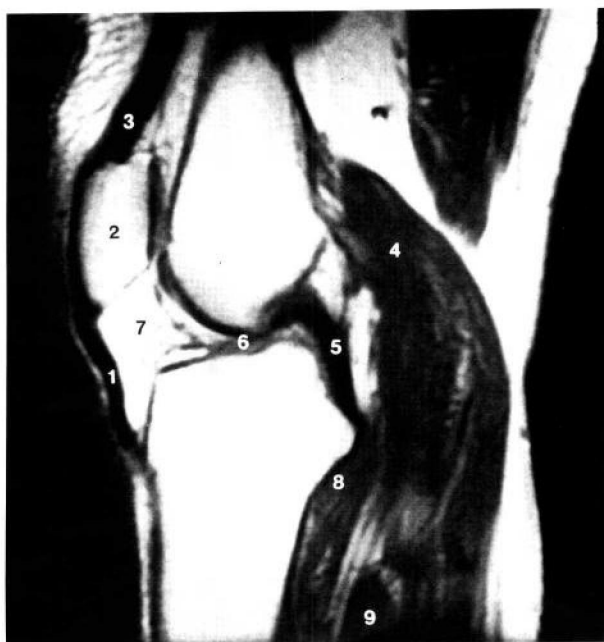

SE 500/20

## Extremity Coil

1. medial femoral condyle
2. medial meniscus
3. semimembranosus tendon
4. semitendinosus tendon
5. medial gastrocnemius
6. vastus medialis muscle
7. semimembranosus muscle
8. semitendinosus muscle

## 四肢线圈

1. 股骨内髁
2. 内侧半月板
3. 半膜肌腱
4. 半腱肌腱
5. 内侧腓肠肌
6. 股骨内侧肌
7. 半膜肌
8. 半腱肌



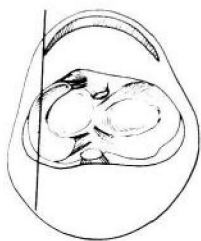

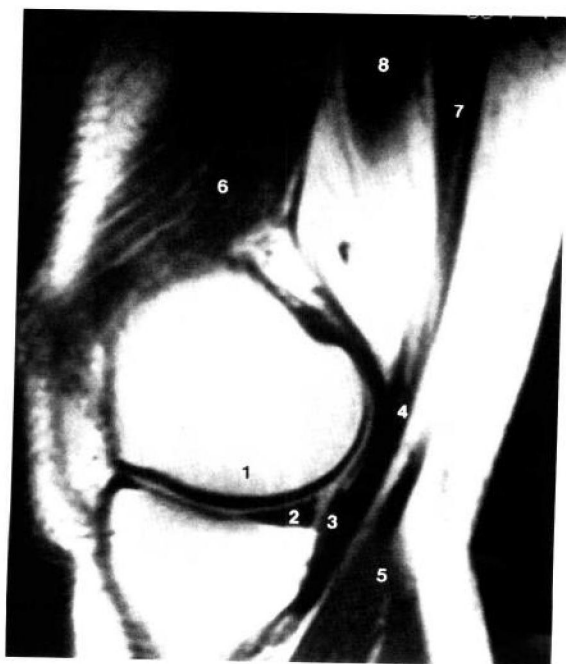

SE 500/20

## Extremity Coil

1. tibia
2. fibula
3. flexor digitorum longus muscle
4. soleus muscle
5. medial gastrocnemius muscle
6. lateral gastrocnemius muscle
7. flexor hallucis longus muscle
8. posterior tibial artery, vein and nerve
9. peroneal artery and vein
10. tibialis posterior muscle
11. anterior tibial artery, vein and deep peroneal nerve
12. peroneus longus and brevis muscles
13. extensor digitorum longus muscle
14. tibialis anterior muscle

## 四肢线圈

1. 胫骨
2. 腓骨
3. 趾长屈肌
4. 比目鱼肌
5. 内侧腓肠肌
6. 外侧腓肠肌
7. 拇长屈肌
8. 胫后动脉静脉和神经
9. 腓骨动脉和静脉
10. 胫骨后肌
11. 胫骨前动脉、静脉和腓骨深静脉
12. 腓骨长肌和短肌
13. 趾长深肌
14. 胫骨前肌



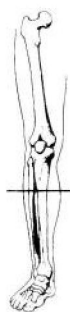

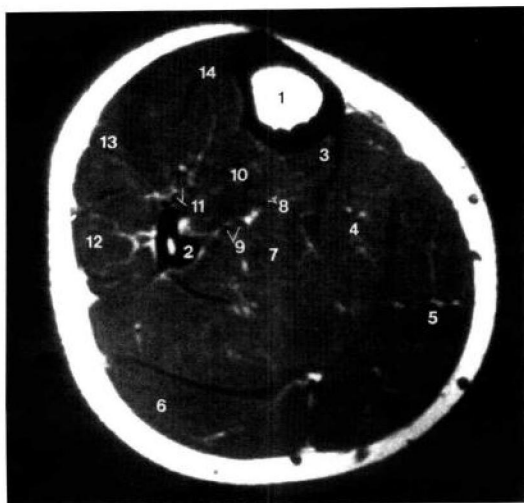

Lateral 外侧

SE 500/20

Medial 内侧

## Extremity Coil

1. tibia
2. fibula
3. tibialis posterior muscle
4. flexor digitorum longus muscle
5. posterior tibial artery, vein and nerve
6. soleus muscle
7. medial gastrocnemius muscle
8. lesser saphenous vein
9. peroneus longus and brevis muscles
10. extensor digitorum longus muscle
11. tibialis anterior muscle

## 四肢线圈

1. 胫骨
2. 腓骨
3. 胫骨后肌
4. 趾长屈肌
5. 胫骨后动脉, 静脉和神经
6. 比目鱼肌
7. 内侧腓肠肌
8. 小隐静脉
9. 腓骨长肌和短肌
10. 趾长伸肌
11. 胫骨前肌



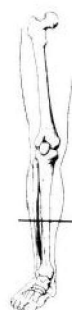

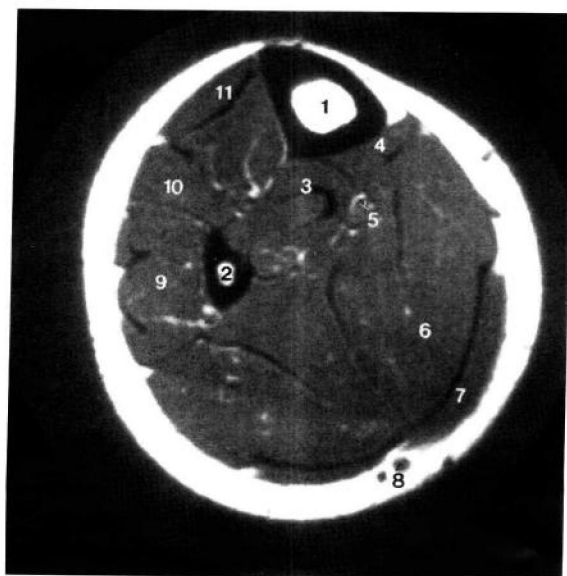

Lateral 外侧

SE 500/20

Medial 内侧

## Extremity Coil

1. tibia
2. fibula
3. tibialis posterior muscle
4. flexor digitorum longus muscle
5. posterior tibial artery, vein and nerve
6. soleus muscle
7. gastrocnemius aponeurosis
8. peroneus longus and brevis muscles
9. flexor hallucis longus muscle
10. extensor digitorum longus muscle
11. extensor hallucis longus muscle
12. tibialis anterior muscle

## 四肢线圈

1. 胫骨
2. 腓骨
3. 胫骨后肌
4. 趾长屈肌
5. 胫骨后动脉, 静脉和神经
6. 比目鱼肌
7. 腓肠肌腱膜
8. 腓骨长肌和短肌
9. 拇长屈肌
10. 趾长伸肌
11. 拇长伸肌
12. 胫骨前肌



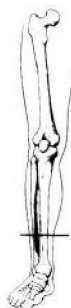

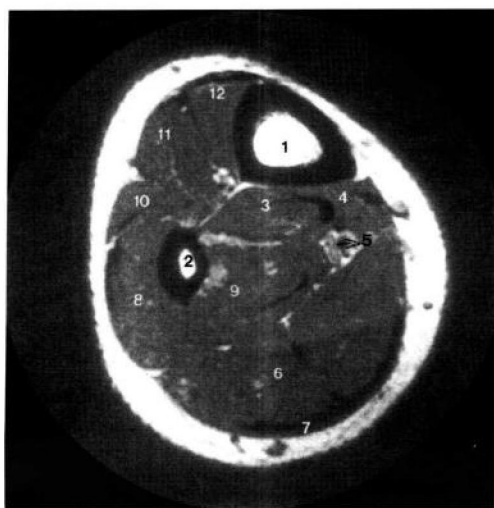

Lateral 外侧

Medial 内侧

## Extremity Coil

- 1.tibia
- 2.fibula
- 3.tibialis posterior tendon
- 4.flexor digitorum longus muscle
- 5.posterior tibial artery, vein and nerve
- 6.Achilles tendon
- 7.sural nerve
- 8.peroneal muscles and tendons
- 9.extensor digitorum longus muscle
- 10.extensor hallucis longus muscle
- 11.tibialis anterior muscle

## 四肢线圈

1. 胫骨
2. 腓骨
3. 胫骨后肌腱
4. 指长屈肌
5. 胫骨后动脉, 静脉和神经
6. 跟腱
7. 腓肠神经
8. 腓骨肌和肌腱
9. 趾长伸肌
10. 拇长伸肌
11. 胫骨前肌



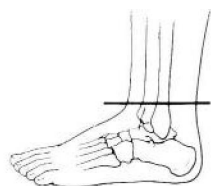

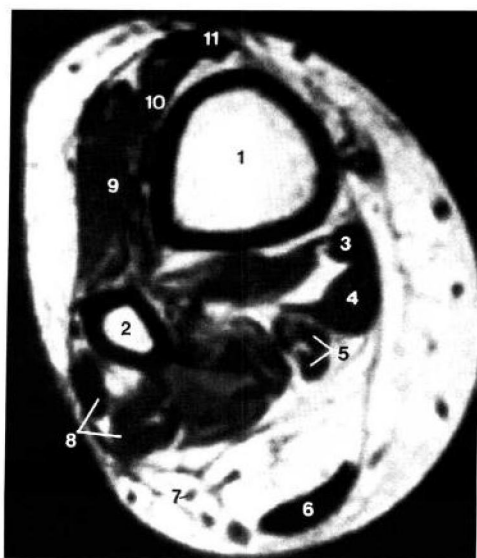

Lateral 外侧

SE 500/20

Medial 内侧

## Extremity Coil

1. tibia
2. fibula
3. tibialis anterior tendon
4. tibialis posterior tendon
5. flexor digitorum longus tendon
6. flexor hallucis longus tendon
7. posterior tibial artery, vein and nerve
8. Achilles tendon
9. peroneus brevis and longus tendons
10. extensor hallucis longus tendon

## 四肢线圈

1. 胫骨
2. 腓骨
3. 胫骨前肌腱
4. 胫骨后肌腱
5. 趾长屈肌腱
6. 拇长屈肌腱
7. 胫骨后动脉、静脉和神经
8. 跟腱
9. 腓骨短肌腱和长肌腱
10. 拇长伸肌腱



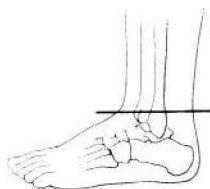

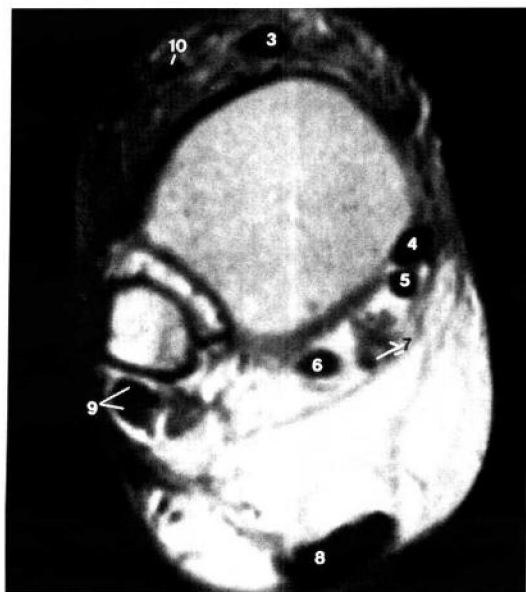

Lateral 外侧

SE 500/20

Medial 内侧

## Extremity Coil

1. tibia
2. fibula
3. tibialis anterior tendon
4. tibialis posterior tendon
5. flexor digitorum longus tendon
6. hallucis longus tendon
7. posterior tibial artery, vein and nerve
8. Achilles tendon
9. peroneus brevis and longus tendons
10. extensor hallucis longus tendon
11. extensor digitorum longus tendons

## 四肢线圈

1. 胫骨
2. 腓骨
3. 胫骨前肌腱
4. 胫骨后肌腱
5. 趾长屈肌腱
6. 拇长肌腱
7. 胫骨后动脉、静脉和神经
8. 跟腱
9. 腓骨短和腓骨长肌腱
10. 拇长伸肌腱
11. 趾长伸肌腱



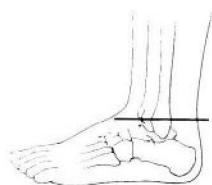

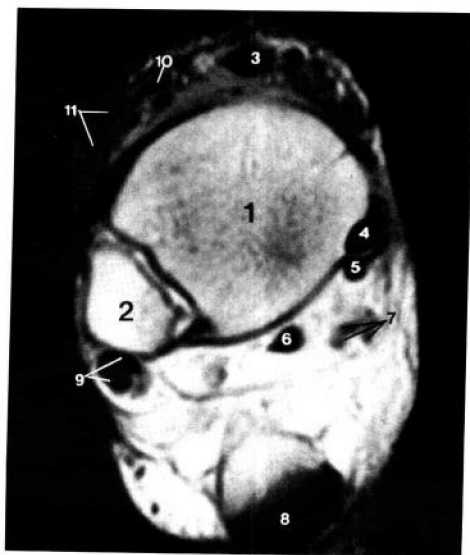

Lateral 外侧

SE 500/20

Medial 内侧

## Extremity Coil

1. medial malleolus
2. lateral malleolus
3. tibialis anterior tendon
4. tibialis posterior tendon
5. flexor digitorum longus tendon
6. flexor hallucis longus tendon
7. calcaneus
8. posterior tibial artery, vein and nerve
9. peroneus brevis and longus tendons

## 四肢线圈

1. 内踝
2. 外踝
3. 胫骨前肌腱
4. 胫骨后肌腱
5. 趾长屈肌腱
6. 拇长屈肌腱
7. 跟骨
8. 胫骨后动脉、静脉和神经
9. 腓骨短肌腱和腓骨长肌腱



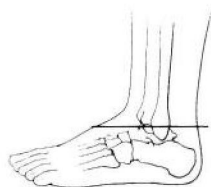

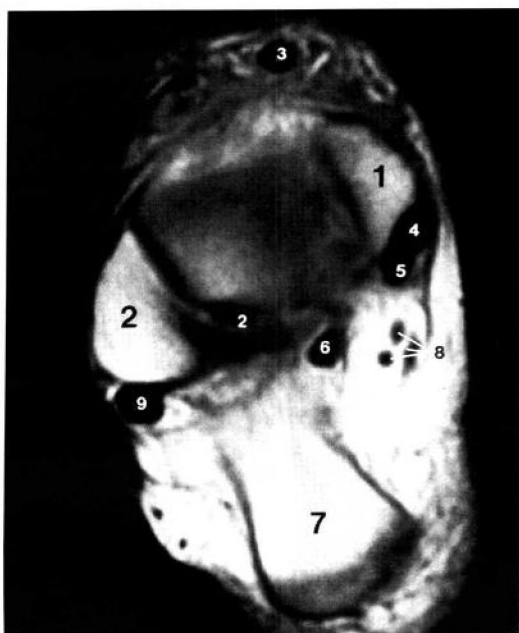

Lateral 外侧

SE 500/20

Medial 内侧

## Extremity Coil

1. talus
2. calcaneus
3. tibialis anterior tendon
4. tibialis posterior tendon
5. flexor digitorum longus tendon
6. flexor hallucis longus tendon
7. peroneal tendons
8. extensor hallucis longus tendon
9. anterior tibial artery

## 四肢线圈

1. 距骨
2. 跟骨
3. 胫骨前肌腱
4. 胫骨后肌腱
5. 趾长屈肌腱
6. 拇长屈肌腱
7. 腓骨肌腱
8. 拇长伸肌腱
9. 胫骨前动脉



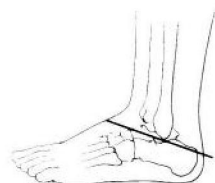

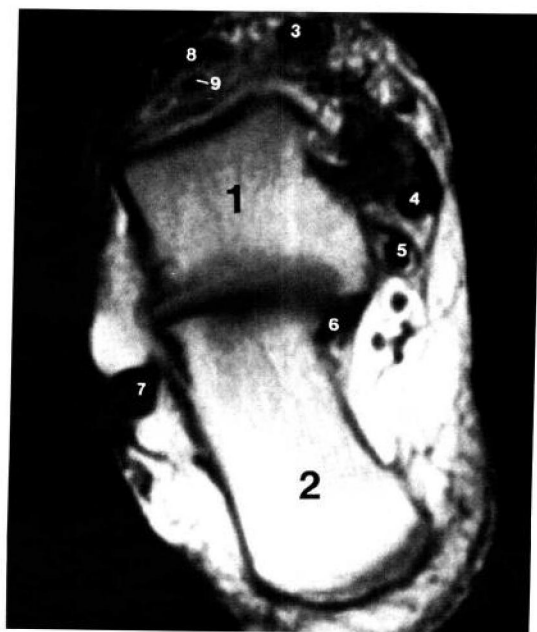

Lateral 外侧

SE 500/20

Medial 内侧

## Extremity Coil

1. talus
2. calcaneus
3. sustentaculum tali
4. tibialis anterior tendon
5. tibialis posterior tendon
6. flexor digitorum longus tendon
7. flexor hallucis longus tendon
8. peroneus brevis tendon
9. peroneus longus tendon
10. extensor hallucis longus tendon
11. dorsalis pedis artery
12. extensor digitorum longus tendons

## 四肢线圈

1. 距骨
2. 跟骨
3. 载距突
4. 胫骨前肌腱
5. 胫骨后肌腱
6. 趾长屈肌腱
7. 拇长屈肌腱
8. 腓骨短肌腱
9. 腓骨长肌腱
10. 拇长伸肌腱
11. 足背动脉
12. 趾长伸肌腱



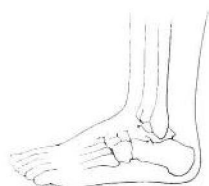

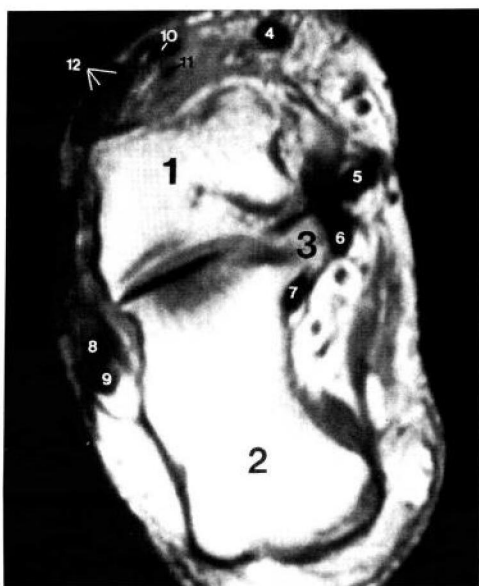

Lateral 外侧

SE 500/20

Medial 内侧

## Extremity Coil

1. calcaneus
2. flexor hallucis longus muscle
3. peroneus brevis muscle
4. quadratus plantae muscle
5. abductor hallucis muscle
6. plantar aponeurosis
7. pre-Achilles fat pad

## 四肢线圈

1. 跟骨
2. 拇长屈肌
3. 腓骨短肌
4. 足底方肌
5. 拇展肌
6. 足底腱膜
7. 跟腱前脂肪垫



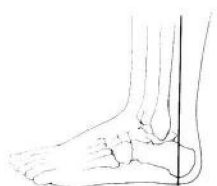

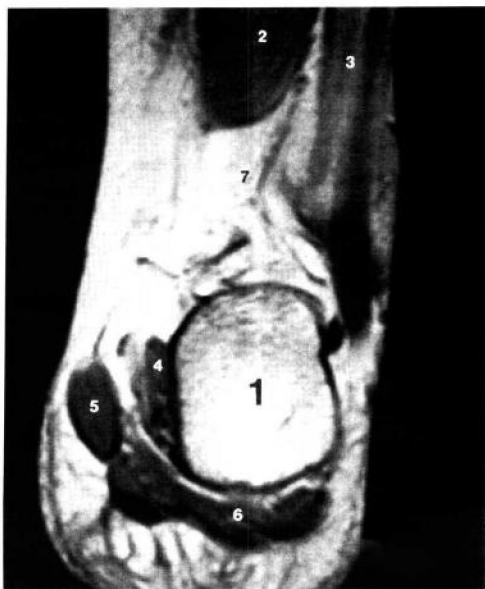

Medial 内侧

SE 2000/20

Lateral 外侧

## Extremity Coil

1. fibula
2. tibia
3. calcaneus
4. tibialis posterior muscle
5. flexor digitorum longus tendon
6. abductor hallucis muscle
7. flexor digitorum brevis muscle
8. abductor digiti minimi muscle
9. peroneus longus tendon
10. peroneus brevis tendon
11. calcaneofibular ligament
12. posterior distal tibiofibular ligament

## 四肢线圈

1. 腓骨
2. 胫骨
3. 跟骨
4. 胫骨后肌
5. 趾长屈肌腱
6. 拇展肌
7. 趾短屈肌
8. 小趾展肌
9. 腓骨长肌腱
10. 腓骨短肌腱
11. 跟腓韧带
12. 胫腓远侧后韧带



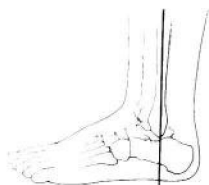

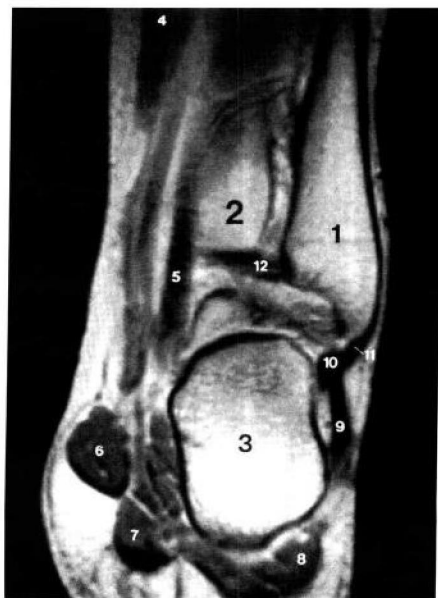

Medial 内侧

SE 2000/20

Lateral 外侧

## Extremity Coil

1. tibia
2. talus
3. sustentaculum tali
4. calcaneus
5. tibiotalar ligament
6. tibiocalcaneal ligament
7. tibialis posterior tendon
8. flexor digitorum longus tendon
9. flexor hallucis longus tendon
10. abductor hallucis muscle

## 四肢线圈

1. 胫骨
2. 距骨
3. 载距突
4. 跟骨
5. 胫距切带
6. 胫跟韧带
7. 胫骨后肌腱
8. 趾长屈肌腱
9. 拇长屈肌腱
10. 拇展肌



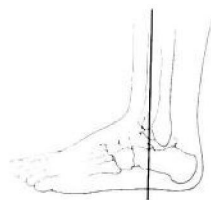

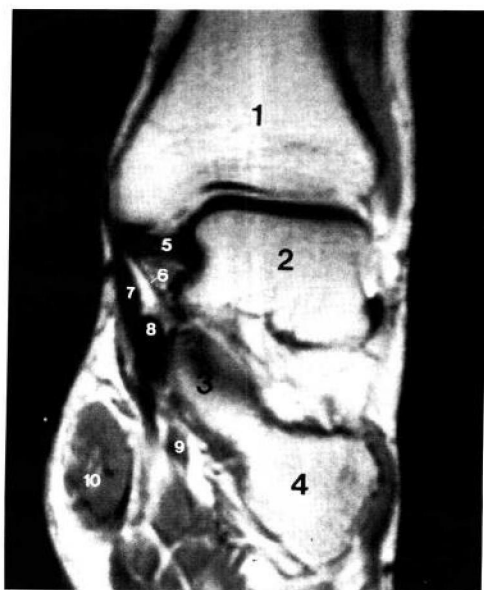

Medial 内侧

SE 2000/20

Lateral 外侧

## Extremity Coil

1. navicular
2. cuboid
3. flexor hallucis brevis muscle
4. flexor hallucis longus tendon
5. flexor digitorum longus tendon
6. medial plantar artery, vein and nerve
7. abductor digiti minimi muscle
8. peroneus longus tendon
9. peroneus brevis tendon
10. extensor digitorum longus tendons

11. extensor hallucis

longus tendons

12. tibialis anterior tendon

## 四肢线圈

1. 足舟骨
2. 骰骨
3. 踇短屈肌
4. 踇长屈肌腱
5. 趾长屈肌腱
6. 足底内侧动脉、静脉和神经
7. 小趾展肌
8. 腓骨长肌腱
9. 腓骨短肌腱
10. 趾长伸肌腱
11. 踇长伸肌腱
12. 胫骨前肌腱



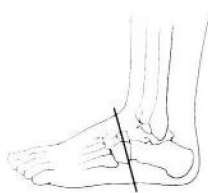

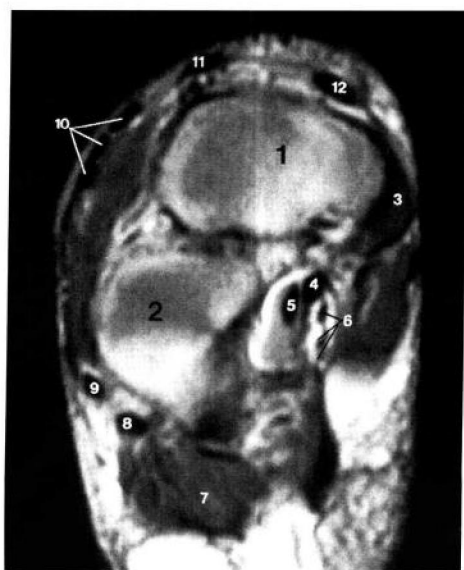

Lateral 外侧

SE 2000/20

Medial 内侧

## Extremity Coil

1. cuboid
2. lateral cuneiform
3. intermediate cuneiform
4. medial cuneiform
5. peroneus brevis tendon
6. peroneus longus tendon
7. abductor digiti minimi muscle
8. lateral plantar artery, vein and nerve
9. flexor digitorum brevis muscle
10. flexor hallucis and flexor digitorum longus tendons
11. abductor hallucis muscle
12. tibialis anterior tendon

13. extensor hallucis longus tendon
14. extensor digitorum longus tendons

## 四肢线圈

1. 骰骨
2. 外侧楔骨
3. 中间楔骨
4. 内侧楔骨
5. 腓骨短肌腱
6. 腓骨长肌腱
7. 小趾展肌
8. 足底外侧动脉, 静脉和神经
9. 趾短屈肌
10. 跗屈肌腱和趾长屈肌腱
11. 跗展肌
12. 胫骨前肌腱
13. 跗长伸肌腱
14. 趾长伸肌腱



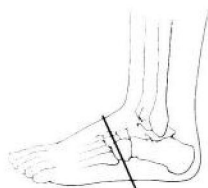

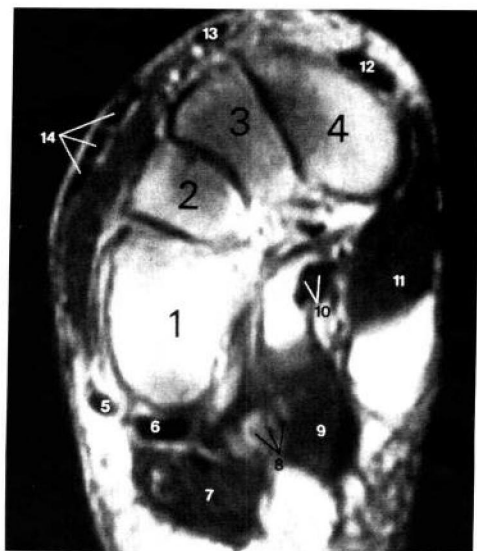

Lateral 外侧

SE 2000/20

Medial 内侧

## Extremity Coil

- 1-5. 1st through 5th metatarsals
6. extensor hallucis longus tendon
7. abductor hallucis muscle
8. flexor hallucis brevis muscle
9. adductor hallucis muscle
10. flexor digitorum brevis muscle
11. flexor digitorum longus tendons
12. flexor digiti minimi  
brevis muscle
13. abductor digiti minimi muscle
14. dorsal interosseus muscle 2
15. dorsal interosseus muscle 4

## 四肢线圈

- 1—5. 第1—第5跖骨
6. 踇长伸肌腱
7. 踇展肌
8. 踇短屈肌
9. 踇收肌
10. 趾短屈肌
11. 趾长屈肌腱
12. 小趾短屈腱
13. 小指展肌
14. 背侧骨间肌 2
15. 背侧骨间肌 4



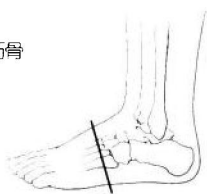

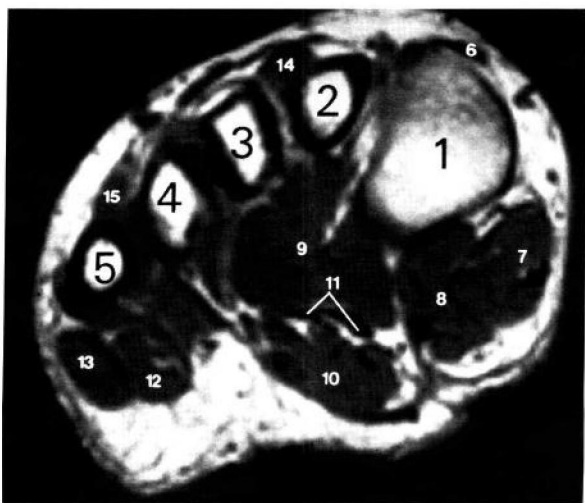

Lateral 外侧

SE 2000/20

Medial 内侧

## Extremity Coil

- 1-5. 1st through 5th metatarsals
6. extensor hallucis longus tendon
7. abductor hallucis muscle
8. flexor hallucis brevis muscle
9. flexor hallucis longus tendon
10. adductor hallucis muscle
11. flexor digitorum brevis muscle
12. plantar interosseous muscles
13. flexor digiti minimi brevis muscle
14. abductor digiti minimi muscle

di. dorsal interosseous muscles

## 四肢线圈

1—5. 第1—第5 跖骨

6. 踇长伸肌腱
7. 踇展肌
8. 踇短屈肌
9. 踇长屈肌腱
10. 踇收肌
11. 趾短屈肌
12. 足底骨间肌
13. 小趾短屈肌
14. 小趾展肌

di. 背侧骨间肌



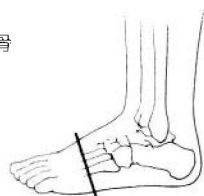

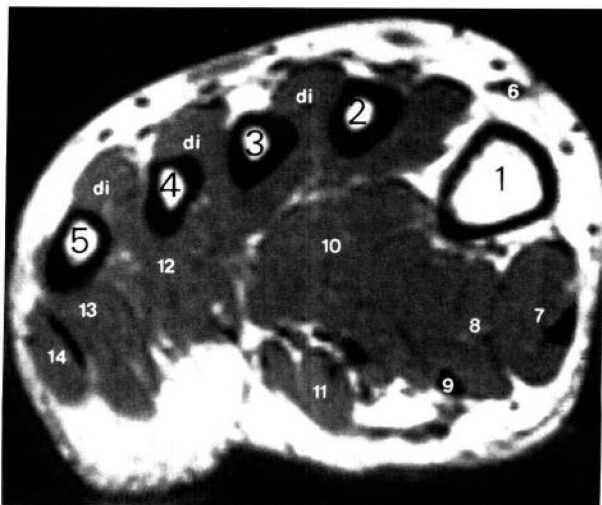

Lateral 外侧

SE 2000/20

Medial 内侧

## Extremity Coil

1. tibia
2. talus
3. sustentaculum tali
4. calcaneus
5. navicular
6. medial cuneiform
7. artery of the tarsal canal
8. flexor hallucis longus tendon
9. abductor hallucis muscle
10. Achilles tendon

## 四肢线圈

1. 胫骨
2. 距骨
3. 载距突
4. 跟骨
5. 足舟骨
6. 内侧楔骨
7. 跗管动脉
8. 跖长屈肌腱
9. 跖展肌
10. 跟腱



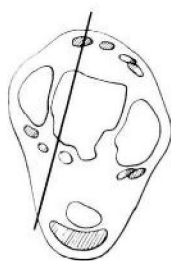

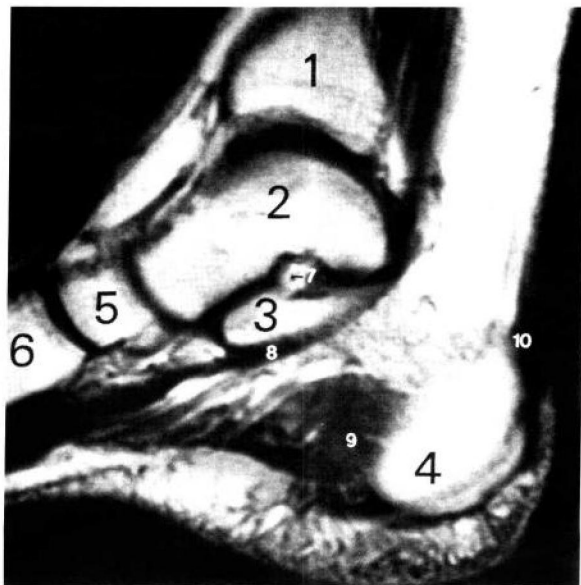

SE 500/20

## Extremity Coil

1. tibia
2. talus
3. navicular
4. calcaneus
5. flexor hallucis longus muscle
6. soleus muscle
7. Achilles tendon
8. talocalcaneal interosseous ligament
9. quadratus plantae muscle
10. flexor digitorum brevis muscle

## 四肢线圈

1. 胫骨
2. 距骨
3. 足舟骨
4. 跟骨
5. 拇长屈肌
6. 比目鱼肌
7. 跟腱
8. 跟距骨间韧带
9. 足底方肌
10. 趾短屈肌



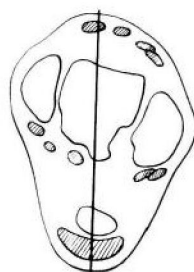

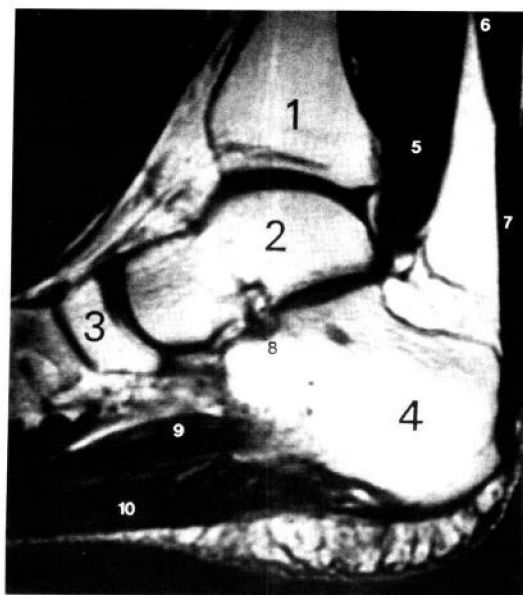

SE 500/20

## Extremity Coil

1. fibula
2. peroneus brevis tendon
3. peroneus longus tendon

## 四肢线圈

1. 腓骨
2. 腓骨短肌腱
3. 腓骨长肌腱



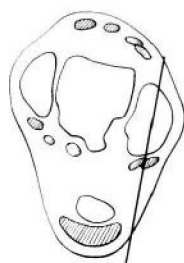

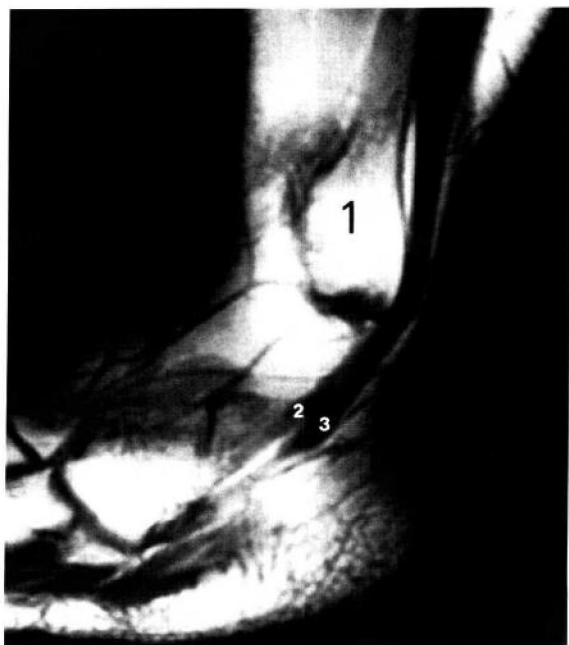

SE 500 20

## Extremity Coil

1. 1st metatarsal
2. medial cuneiform
3. navicular
4. sustentaculum tali
5. abductor hallucis muscle
6. flexor hallucis brevis muscle
7. flexor hallucis longus tendon

## 四肢线圈

1. 第1跖骨
2. 内侧楔骨
3. 足舟骨
4. 载距突
5. 踇展肌
6. 踇短屈肌
7. 踇长屈肌腱



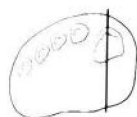

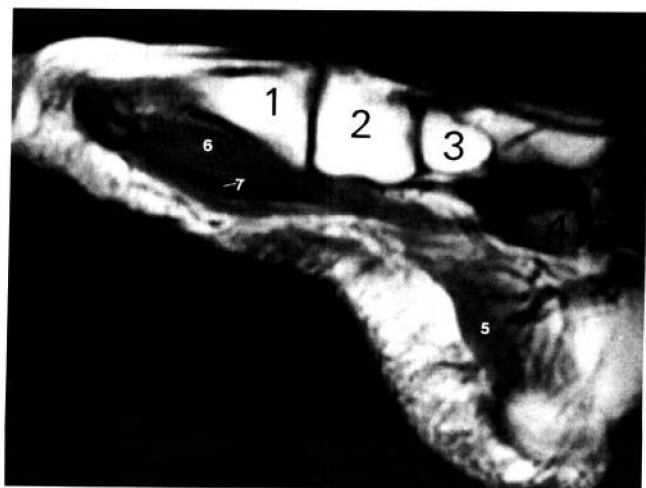

SE 500/20

## Extremity Coil

1. 2nd metatarsal
2. intermediate cuneiform
3. navicular
4. talus
5. calcaneus
6. flexor digitorum brevis muscle
7. flexor digitorum longus tendon
8. adductor hallucis muscle

## 四肢线圈

1. 第2跖骨
2. 中间楔骨
3. 足舟骨
4. 距骨
5. 跟骨
6. 趾短屈肌
7. 趾长屈肌腱
8. 拇收肌



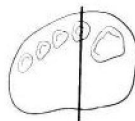

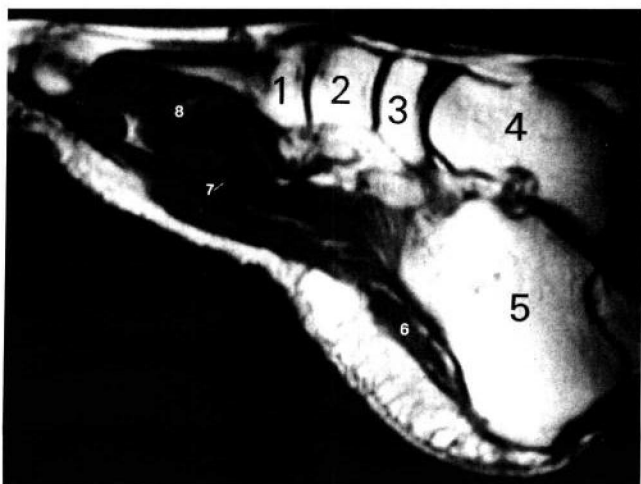

SE 500 20

## Extremity Coil

1. lateral cuneiform
2. cuboid
3. talus
4. calcaneus
5. tarsal canal
6. abductor digiti minimi muscle
7. plantar interosseous muscle

## 四肢线圈

1. 外侧楔骨
2. 骰骨
3. 距骨
4. 跟骨
5. 跗管
6. 小趾展肌
7. 足底骨间肌



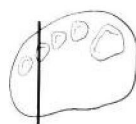

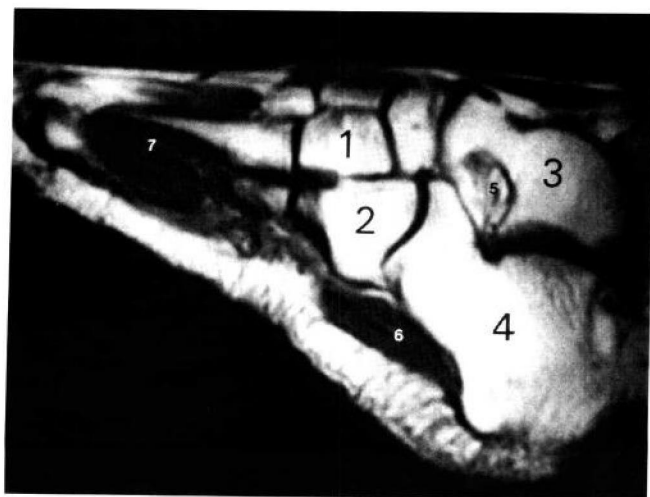

SE 500/20

## Extremity Coil

1. peroneus brevis tendon
2. peroneus longus tendon
3. 5th metatarsal
4. dorsal interosseous muscle
5. flexor digiti minimi brevis muscle

## 四肢线圈

1. 腓骨短肌腱
2. 腓骨长肌腱
3. 第5跖骨
4. 背侧骨间肌
5. 小趾短屈肌



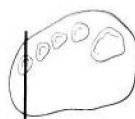

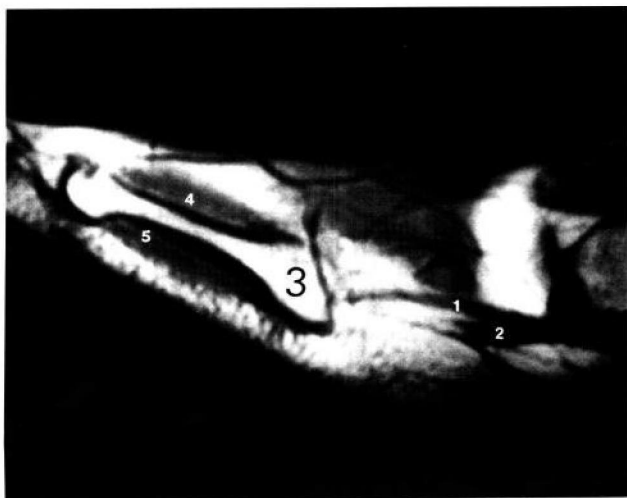

SE 500/20

## Bibliography 参考文献

---

1. Beltran J, Noto AM, Mosure JC, Weiss KL, Zuelzer W, Christoforidis AJ: The knee: surface coil MR imaging at 1.5 T. *Radiology* 1986; 159: 747 — 751.
2. Cahill DR, Orland MJ: *Atlas of Human Cross-Sectional Anatomy*. 1984; Philadelphia, Lea & Febiger.
3. Erickson SJ, Rosengarten JL: MR imaging of the forefoot: normal anatomic findings. *AJR* 1993; 160: 565 — 571.
4. Grant JCB: *Grant's Atlas of Anatomy*. 1962; Baltimore, Williams & Wilkins.
5. Holliday J, Saxon R, Lufken RB, Rauschnig CV, Reicher M, Bassett L, Hanafel W, Barbarie Z, Santi D, Glenn W: Anatomic correlations of magnetic resonance images with cadaver cryosections. *Radiographics* 1985; 5: 887 — 921.
6. Kang HS, Resnick D: *MRI of the Extremities: An Anatomic Atlas*. 1991; Philadelphia, WB Saunders Co.
7. Kieft GJ, Bloein JL, Obermann WR, Verbout AJ, Rozurg PM, Doornvas J: Normal shoulder: MR imaging. *Radiology* 1986; 159: 741 — 745.
8. Link SC, Erickson SJ, Tumins ME: MR imaging of the ankle and foot: normal structure and anatomic variants that may simulate disease. *AJR* 1993; 161: 607—612

[General Information]

书名=骨肌解剖磁共振成像袖珍图谱

页数=97

SS号=10422663